

In the name of Allah, the Most Gracious, the Most Merciful



### Copyright disclaimer

"La faculté" is a website that collects medical documents written by Algerian assistant professors, professors or any other health practicals and teachers from the same field.

Some articles are subject to the author's copyrights.

Our team does not own copyrights for some content we publish.

"La faculté" team tries to get a permission to publish any content; however , we are not able to contact all authors.

If you are the author or copyrights owner of any kind of content on our website, please contact us on: [facadm16@gmail.com](mailto:facadm16@gmail.com) to settle the situation.

All users must know that "La faculté" team cannot be responsible anyway of any violation of the authors' copyrights.

Any lucrative use without permission of the copyrights' owner may expose the user to legal follow-up.



# Radiographie du thorax en cardiologie

Dr Ait Messaoudène.S

Cardiologie A1 CHU Mustapha



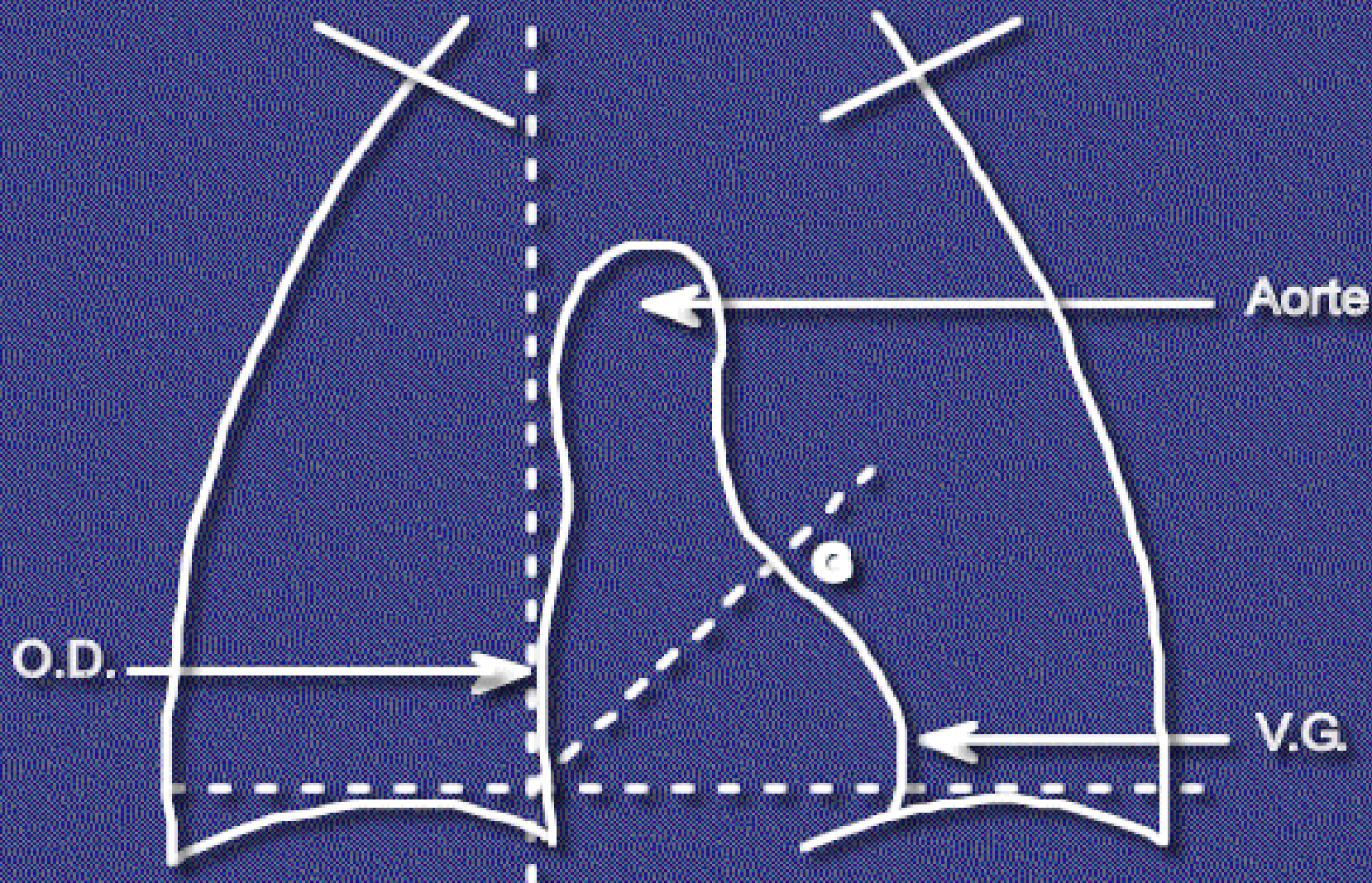

Radiographie thoracique de face normale

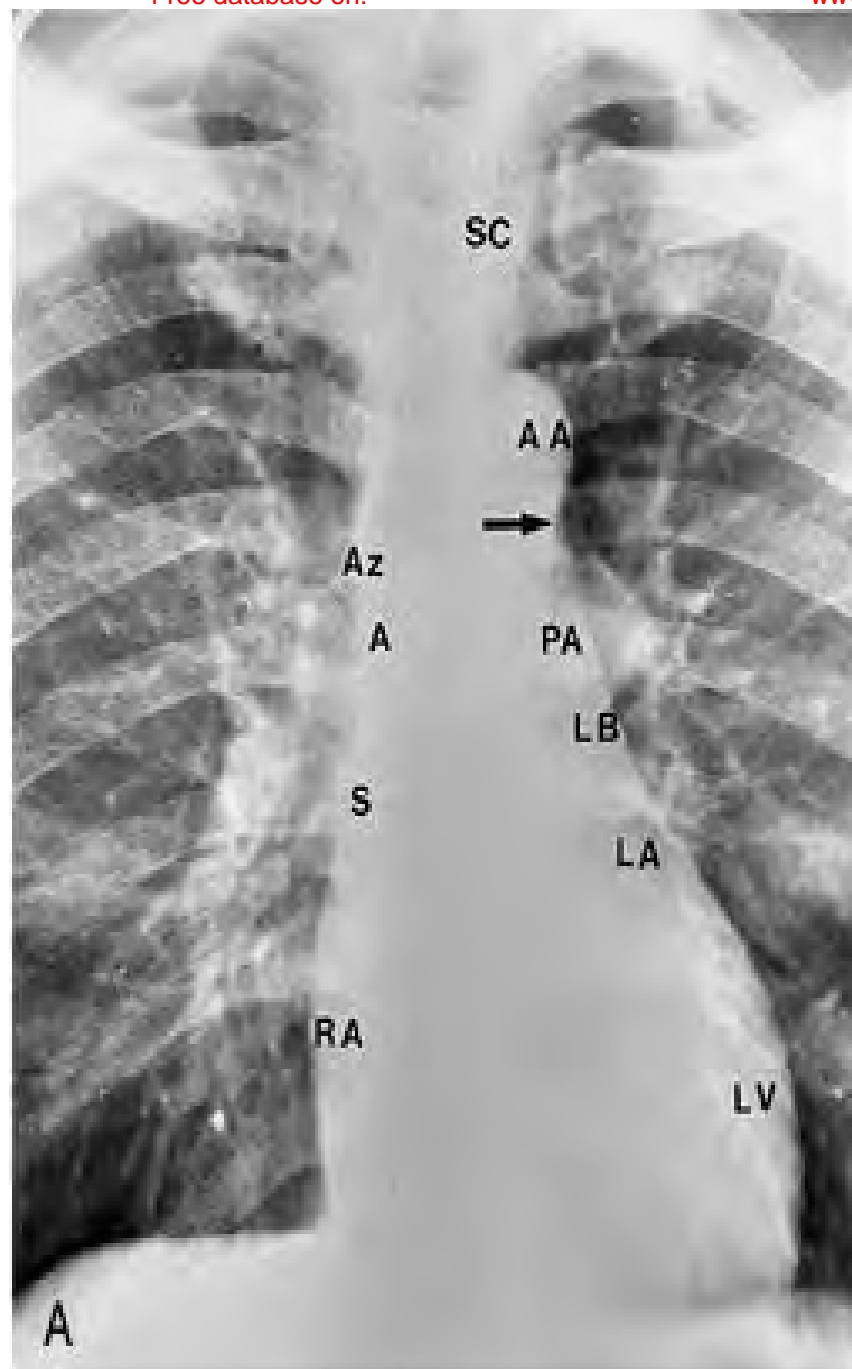

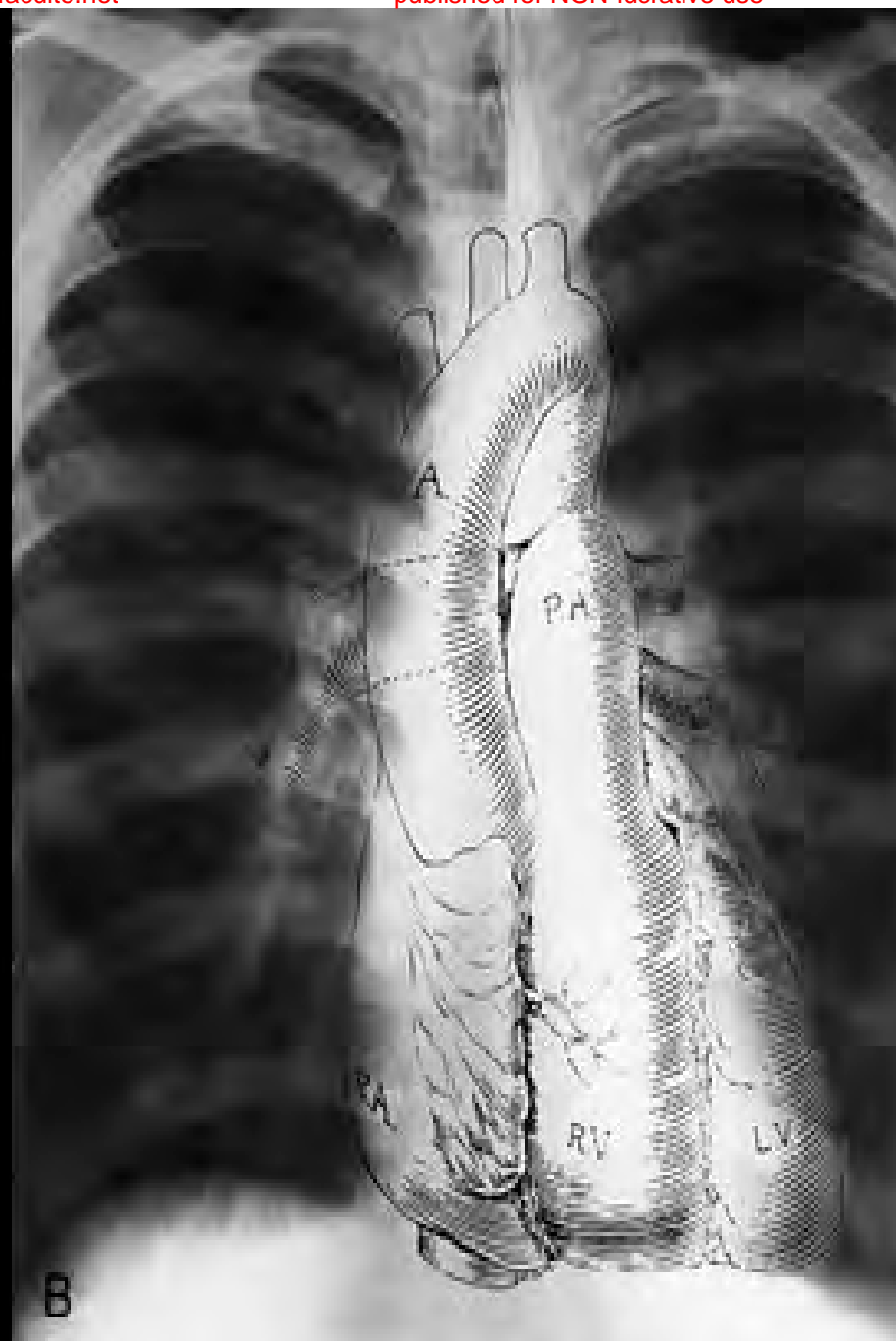

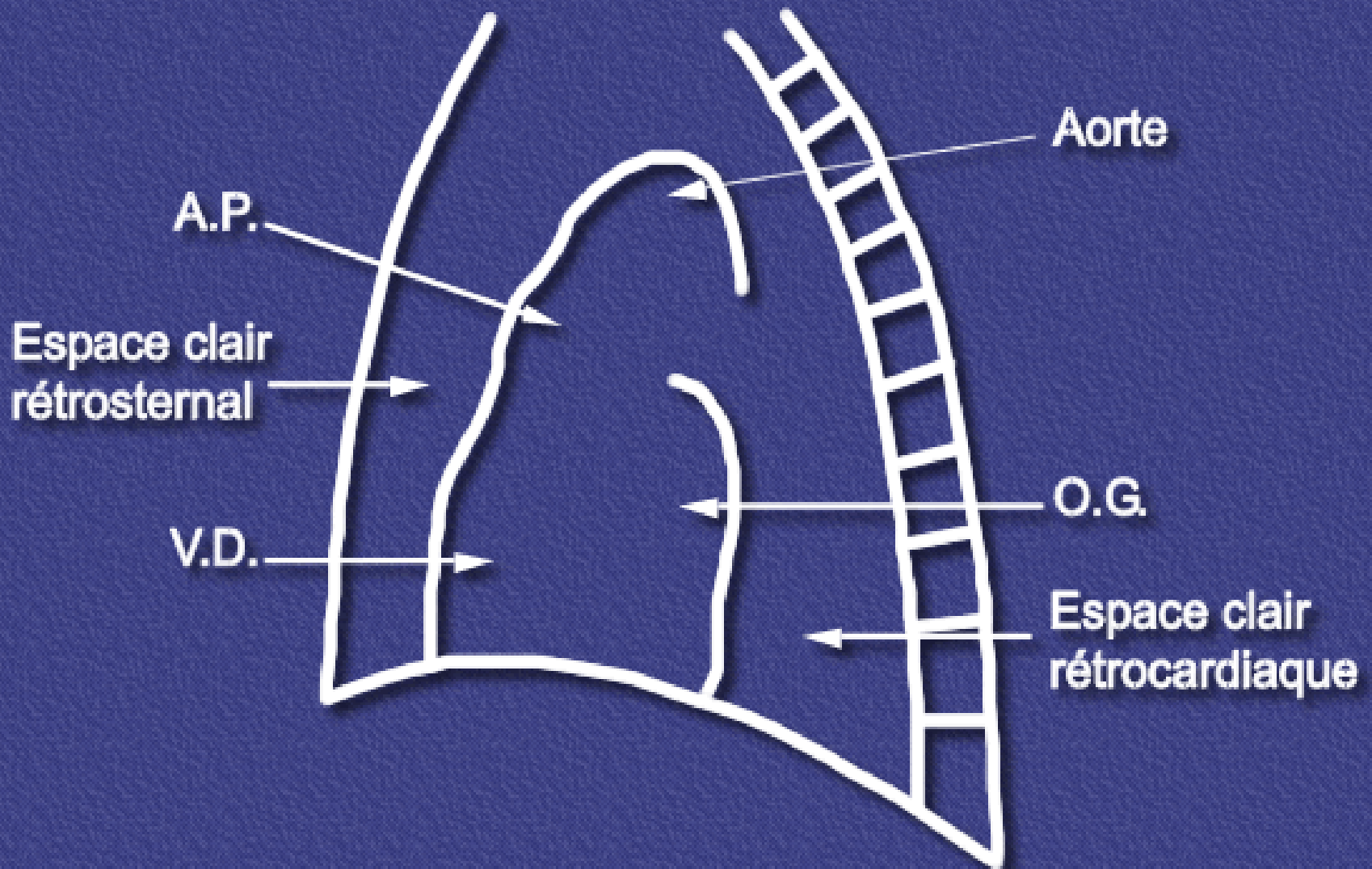

Radiographie thoracique de profil normale

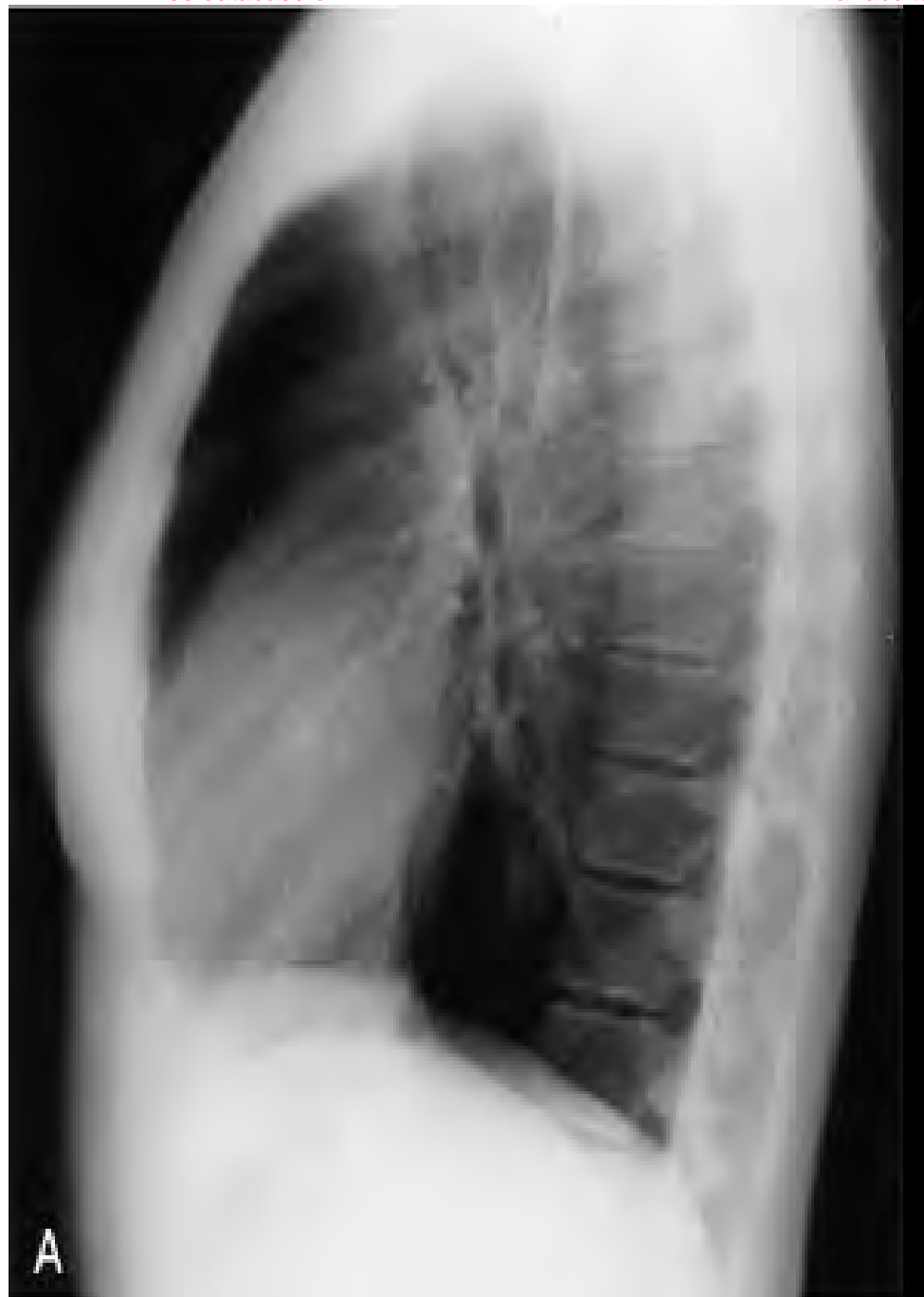

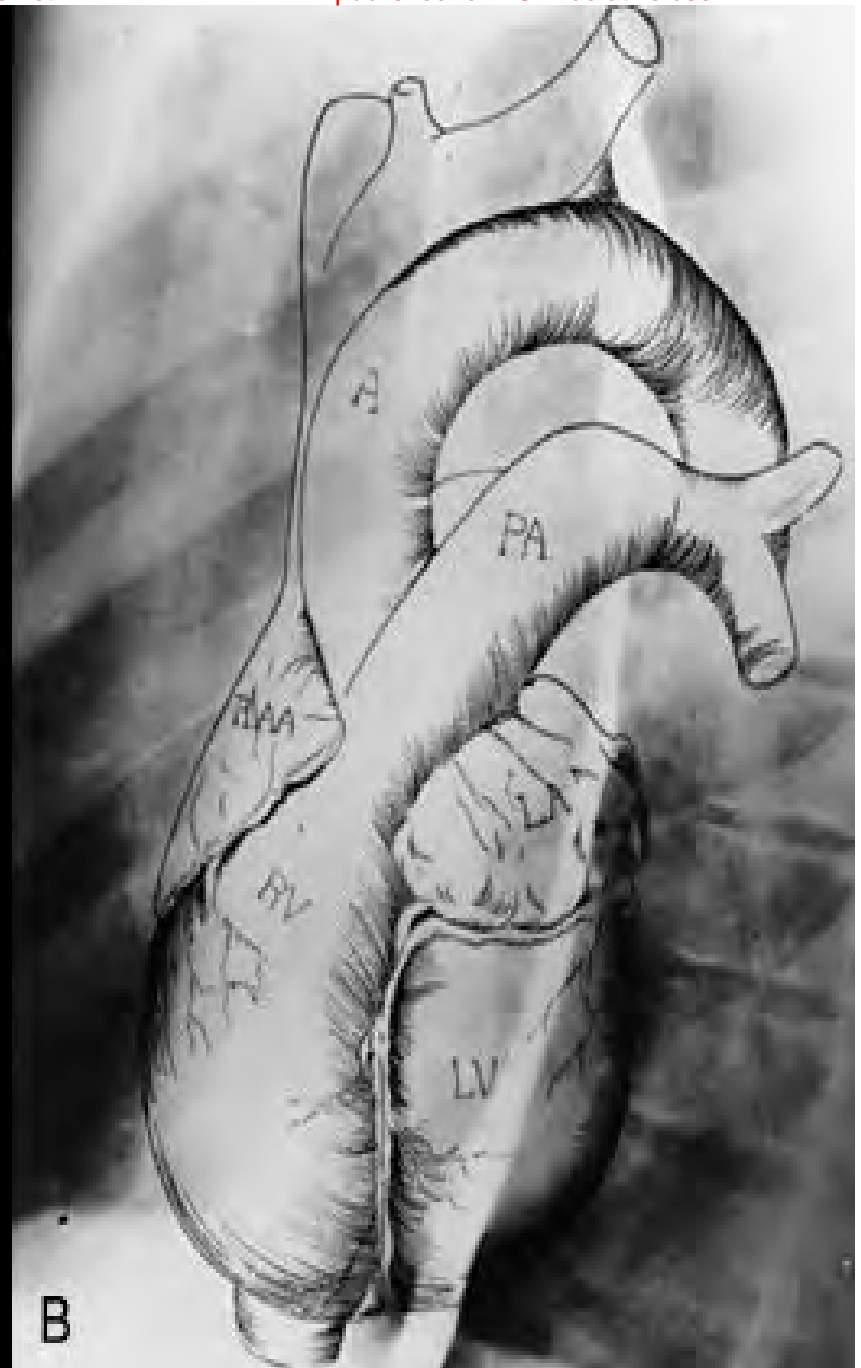

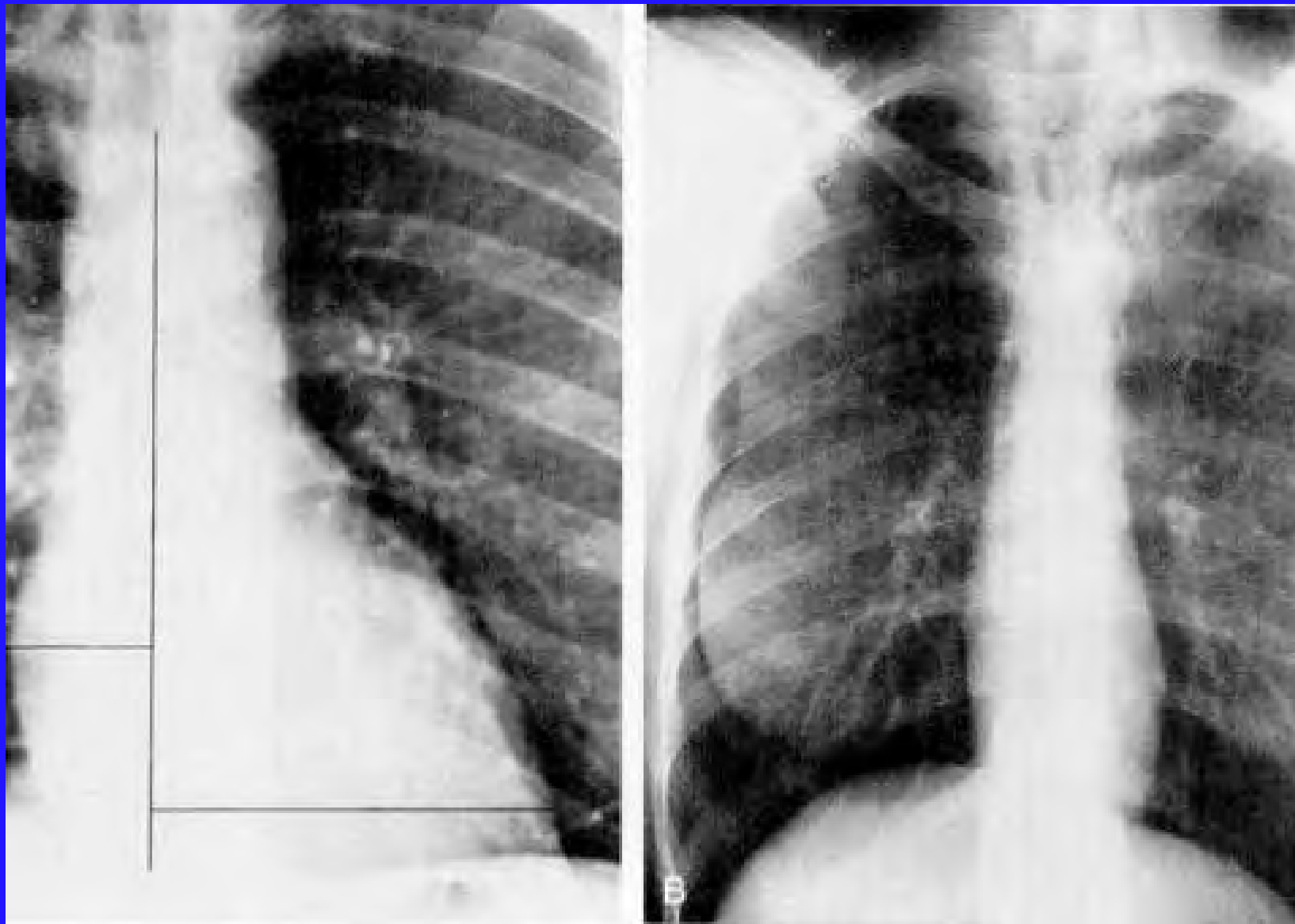

Aspect radiologique du rétrécissement mitral (Face)

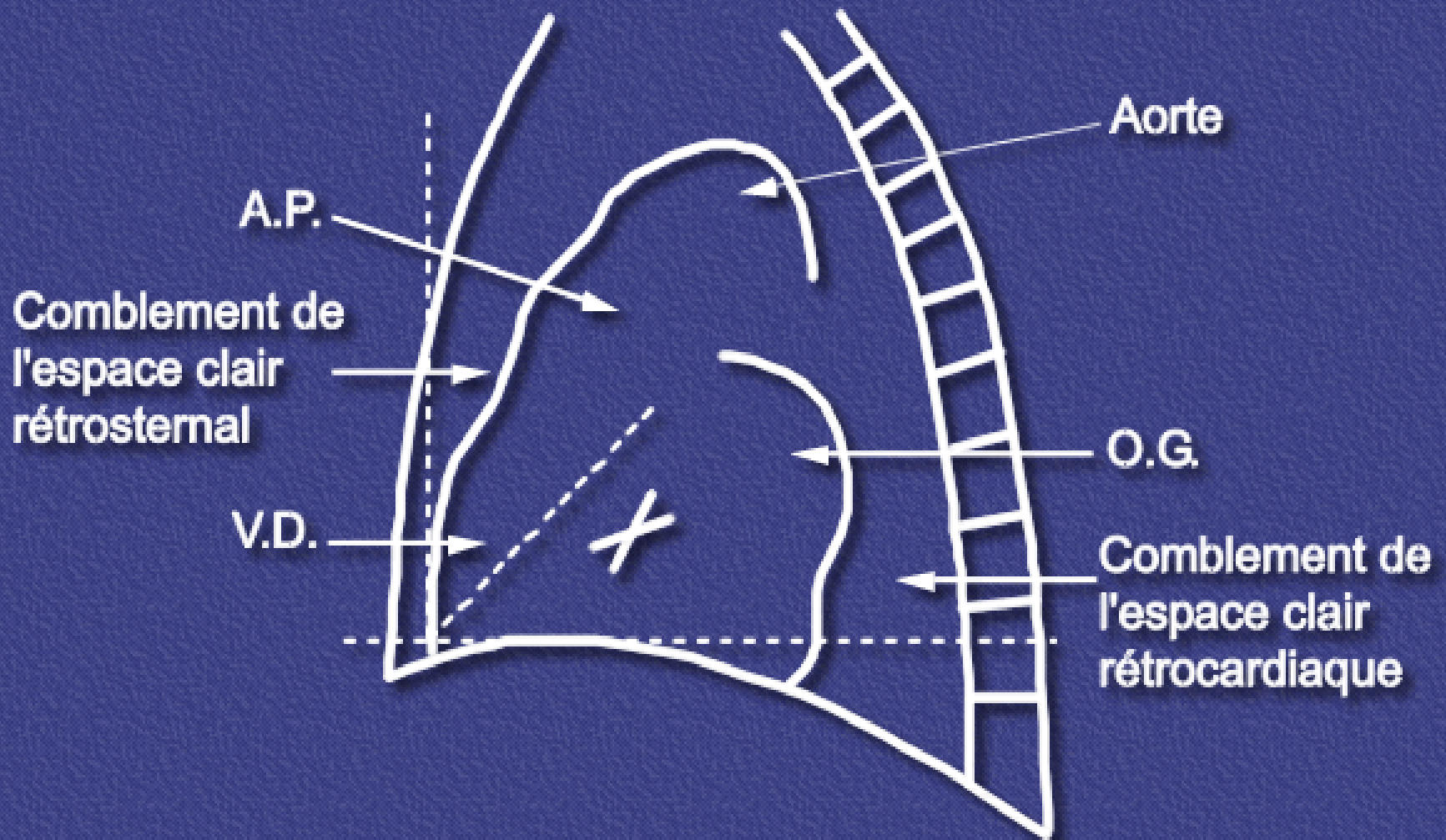

x=localisation des calcifications mitrales

Aspect radiologique du rétrécissement mitral (profil)

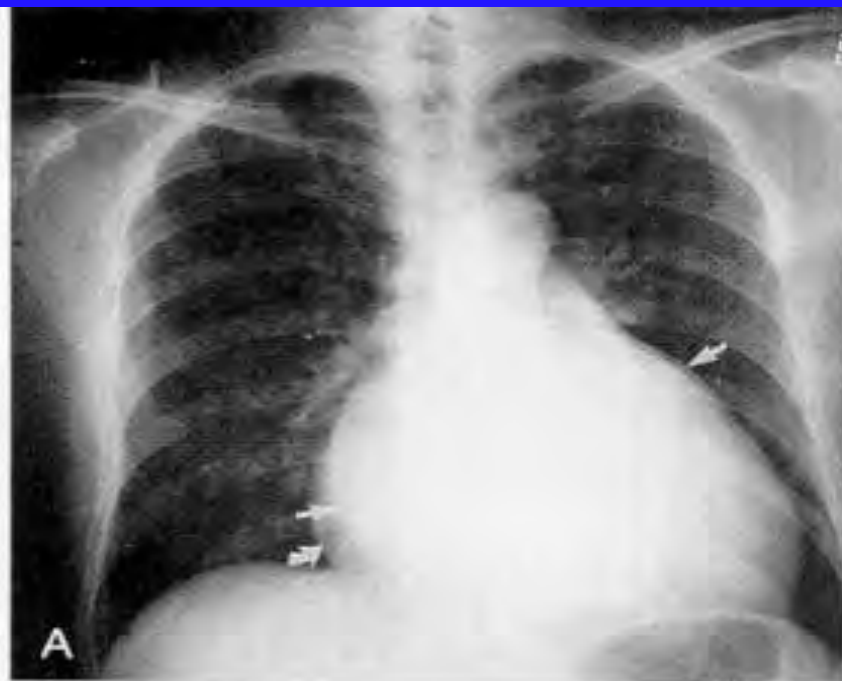

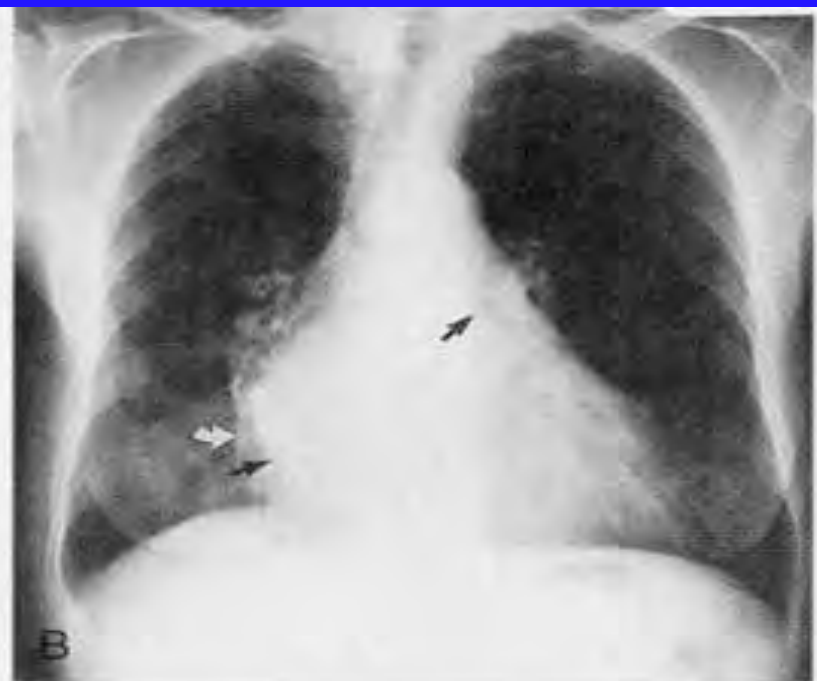

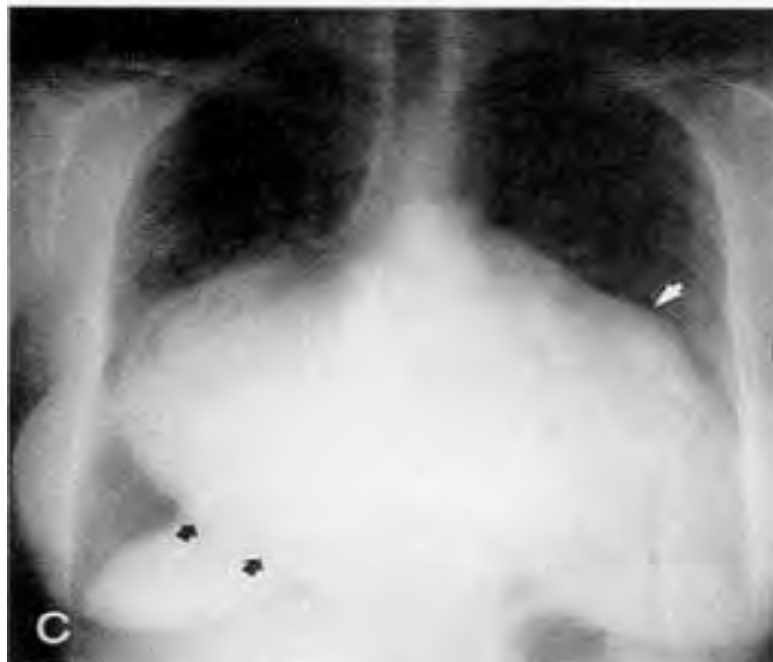

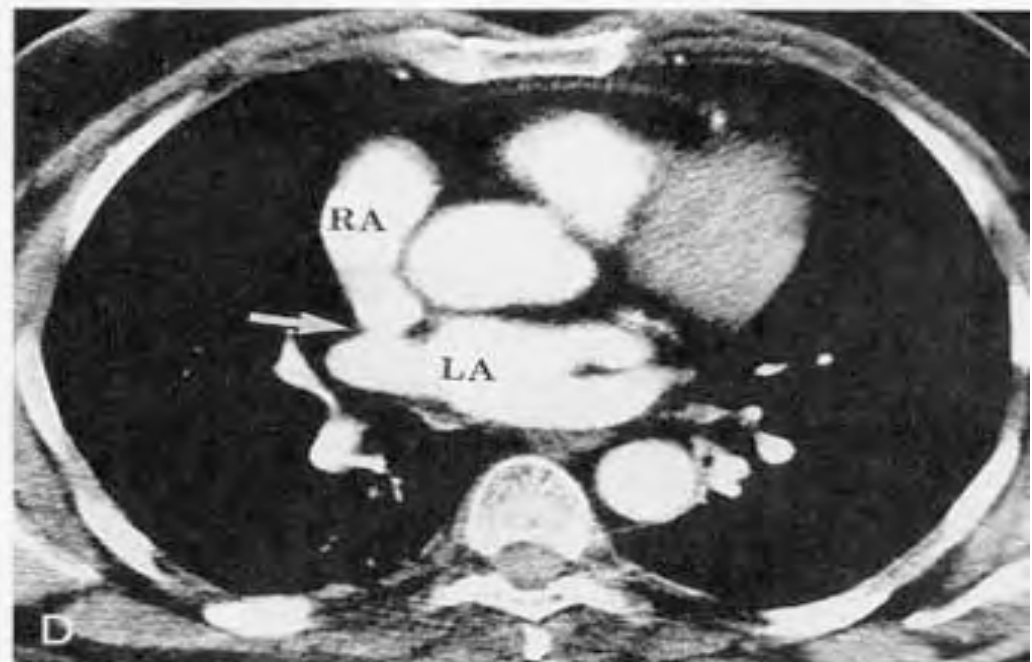

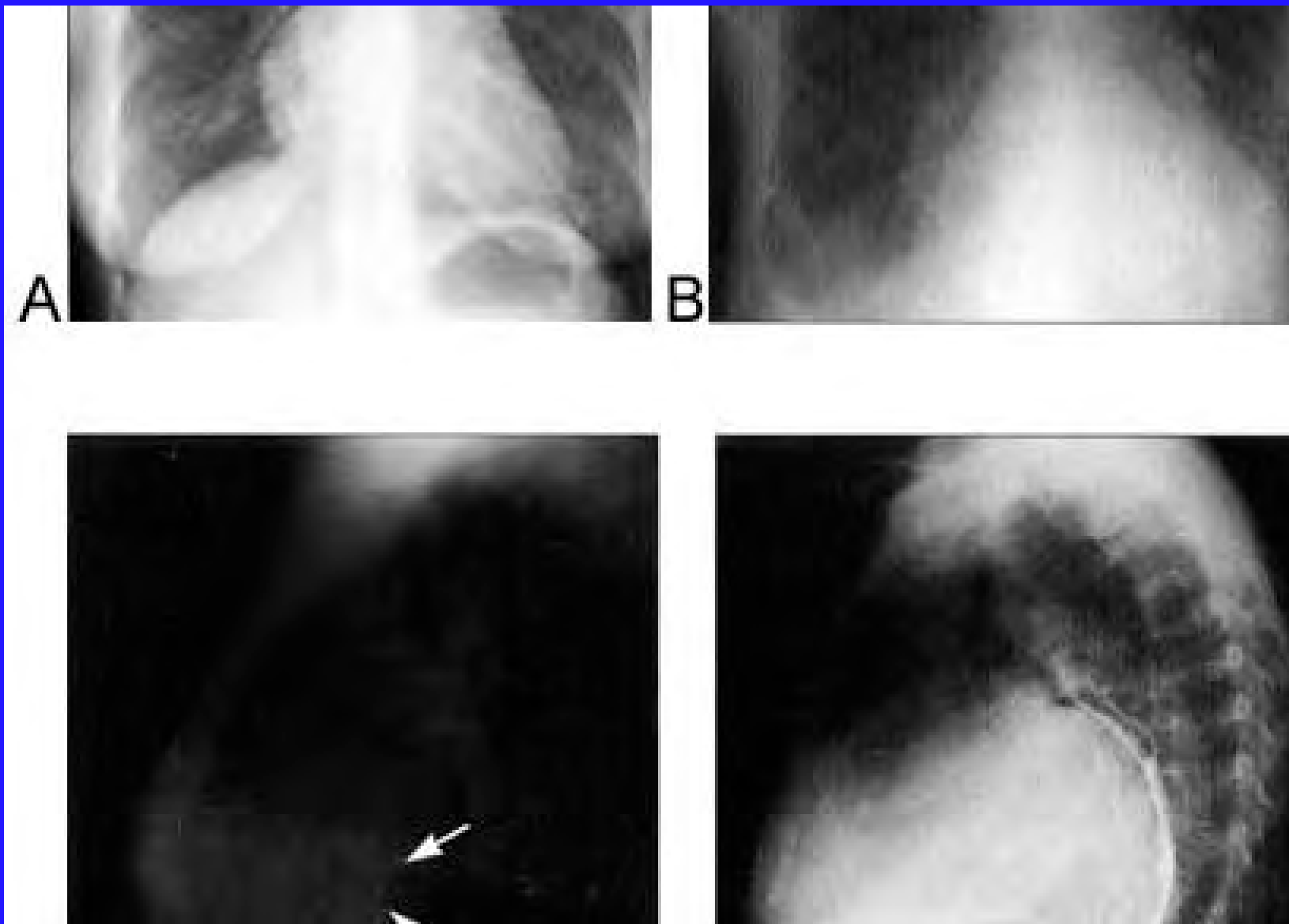

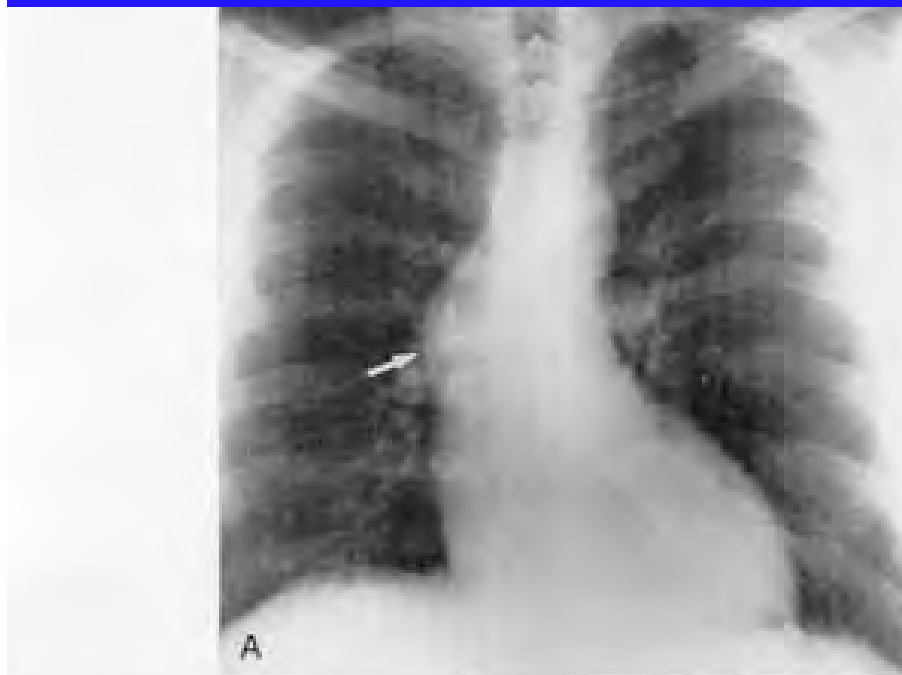

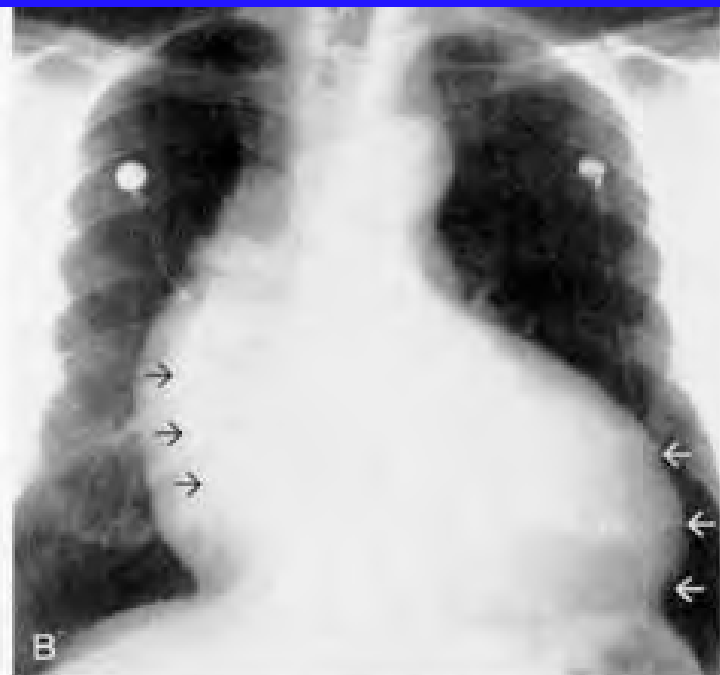

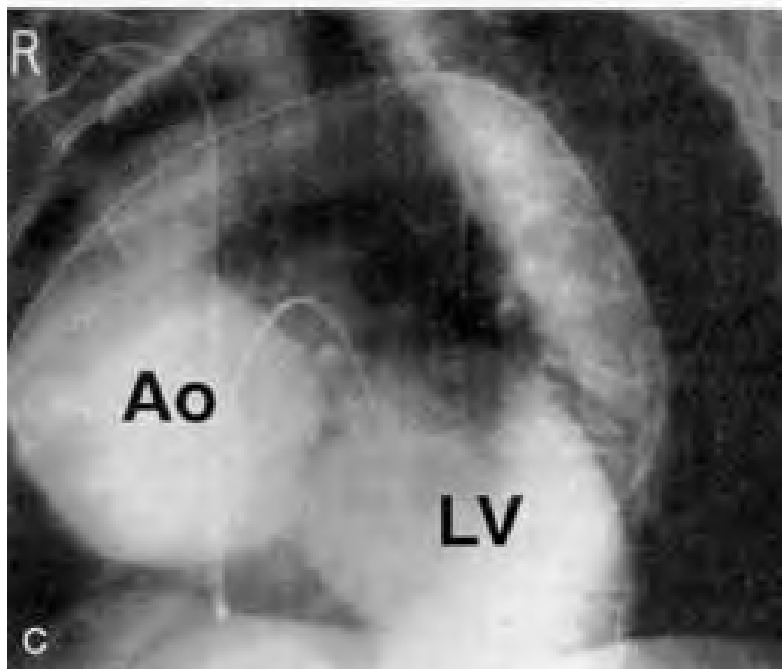

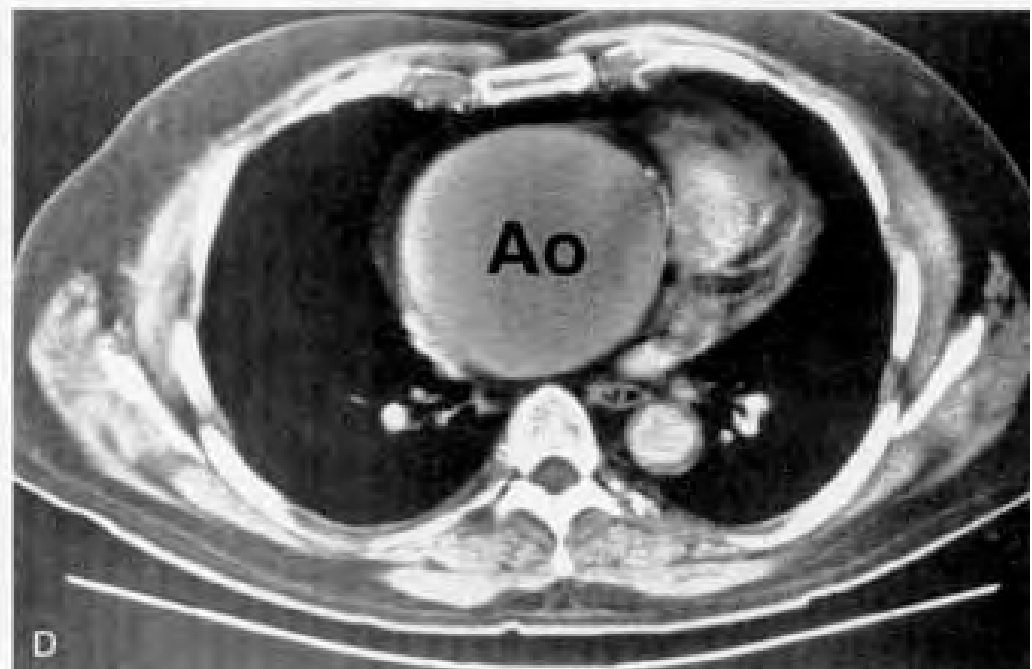

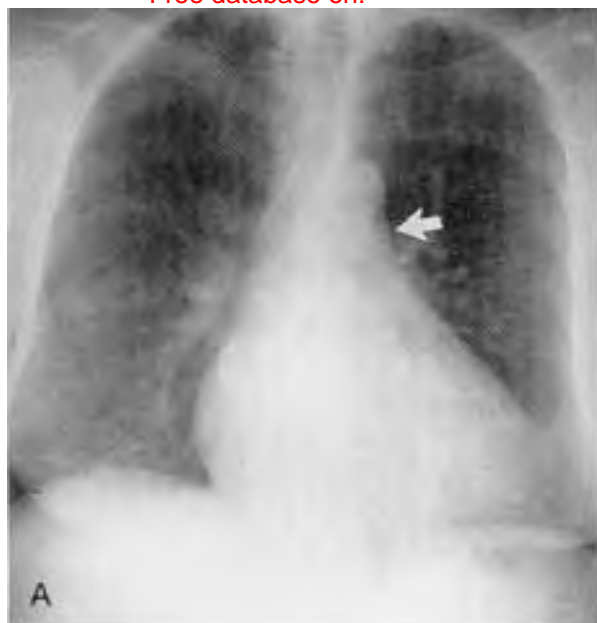

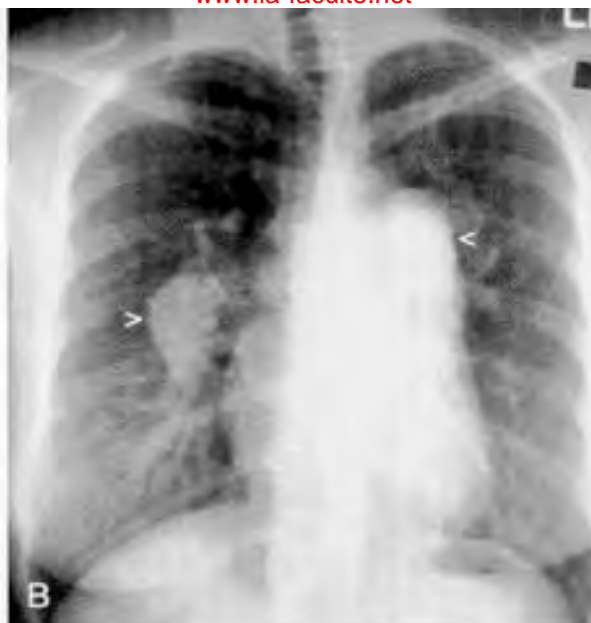

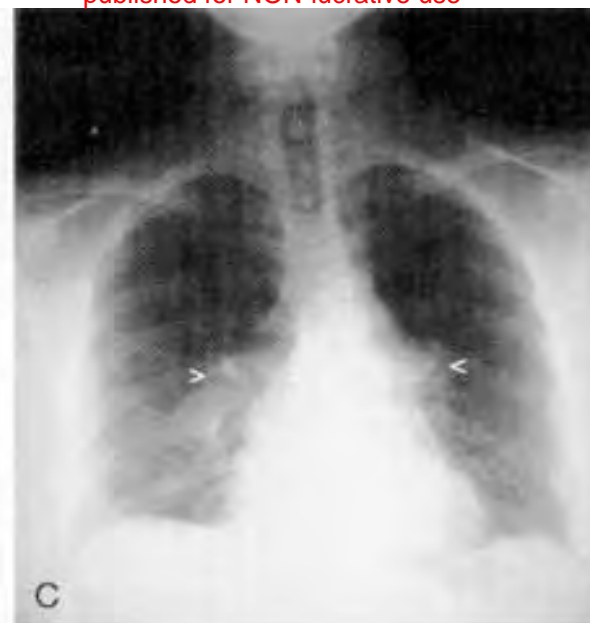

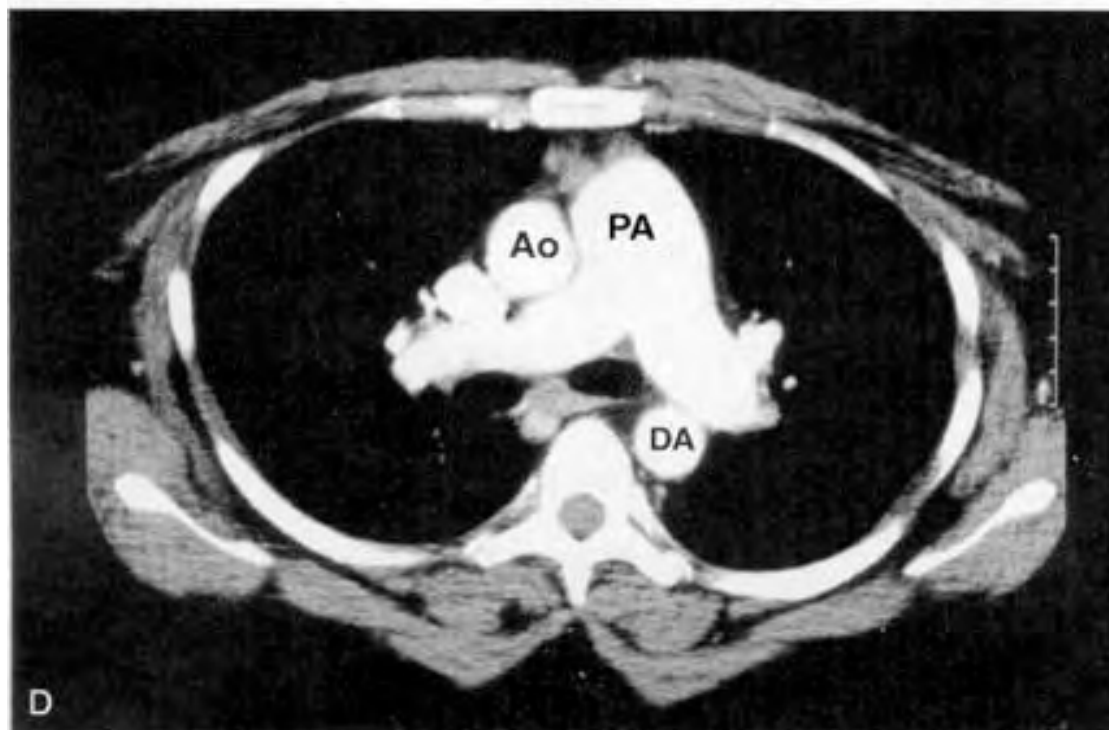

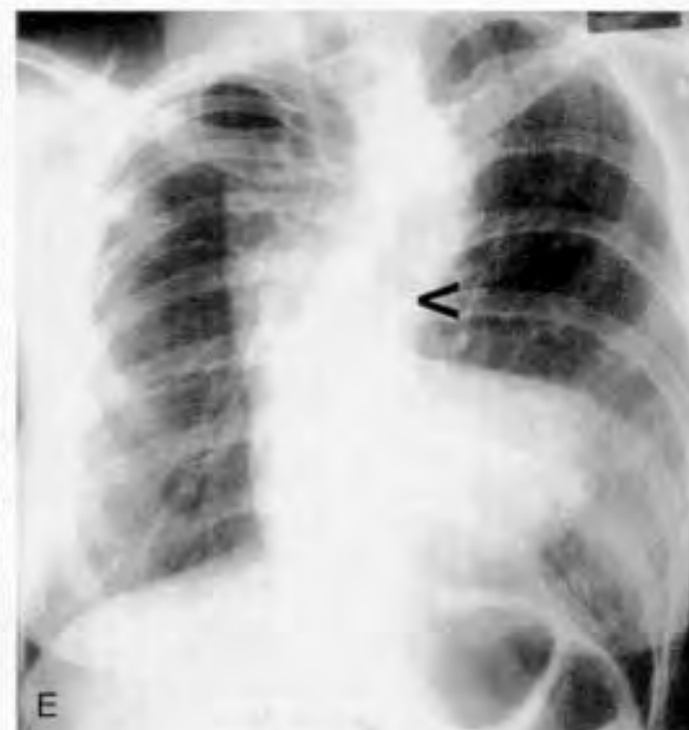

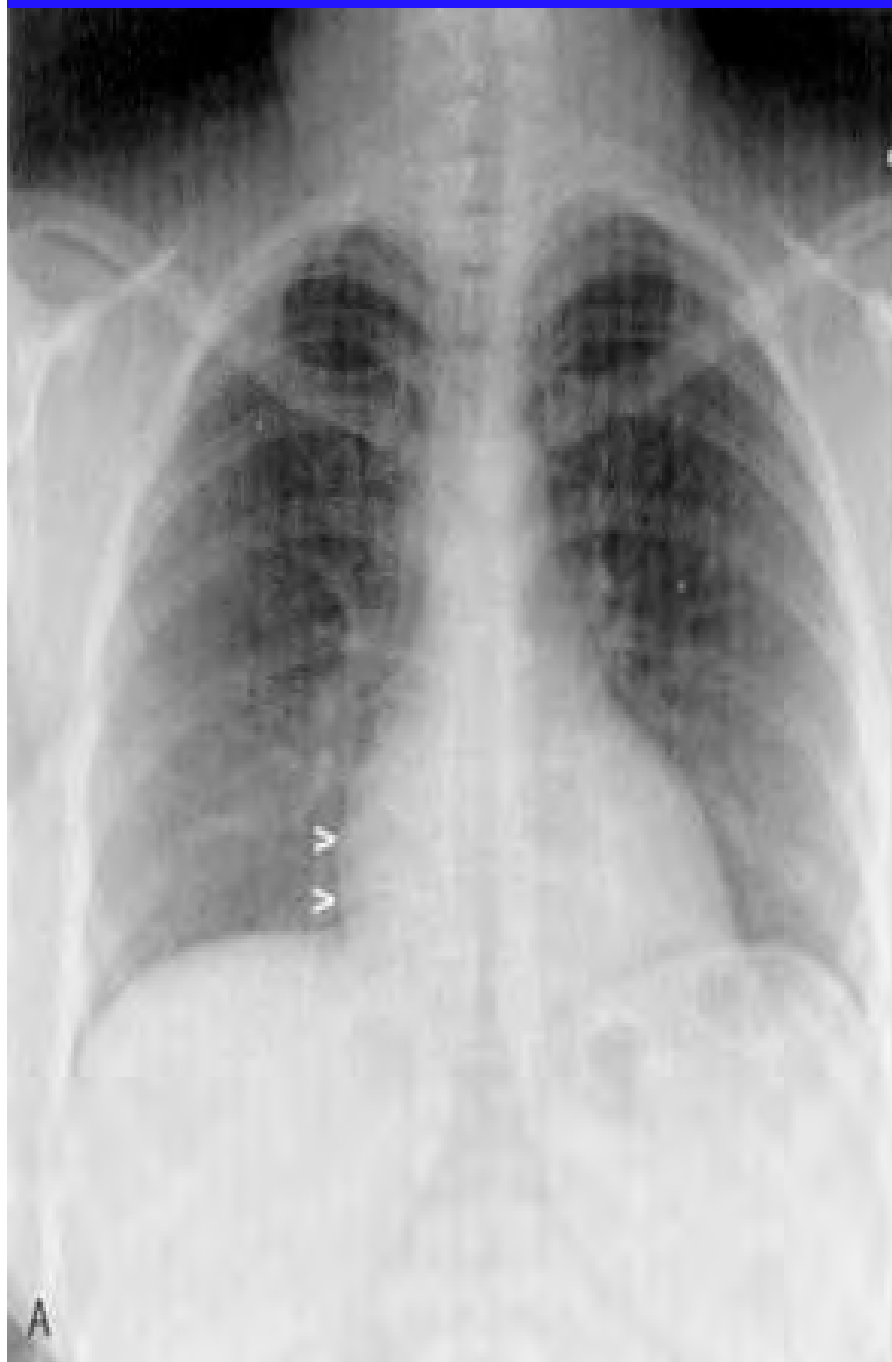

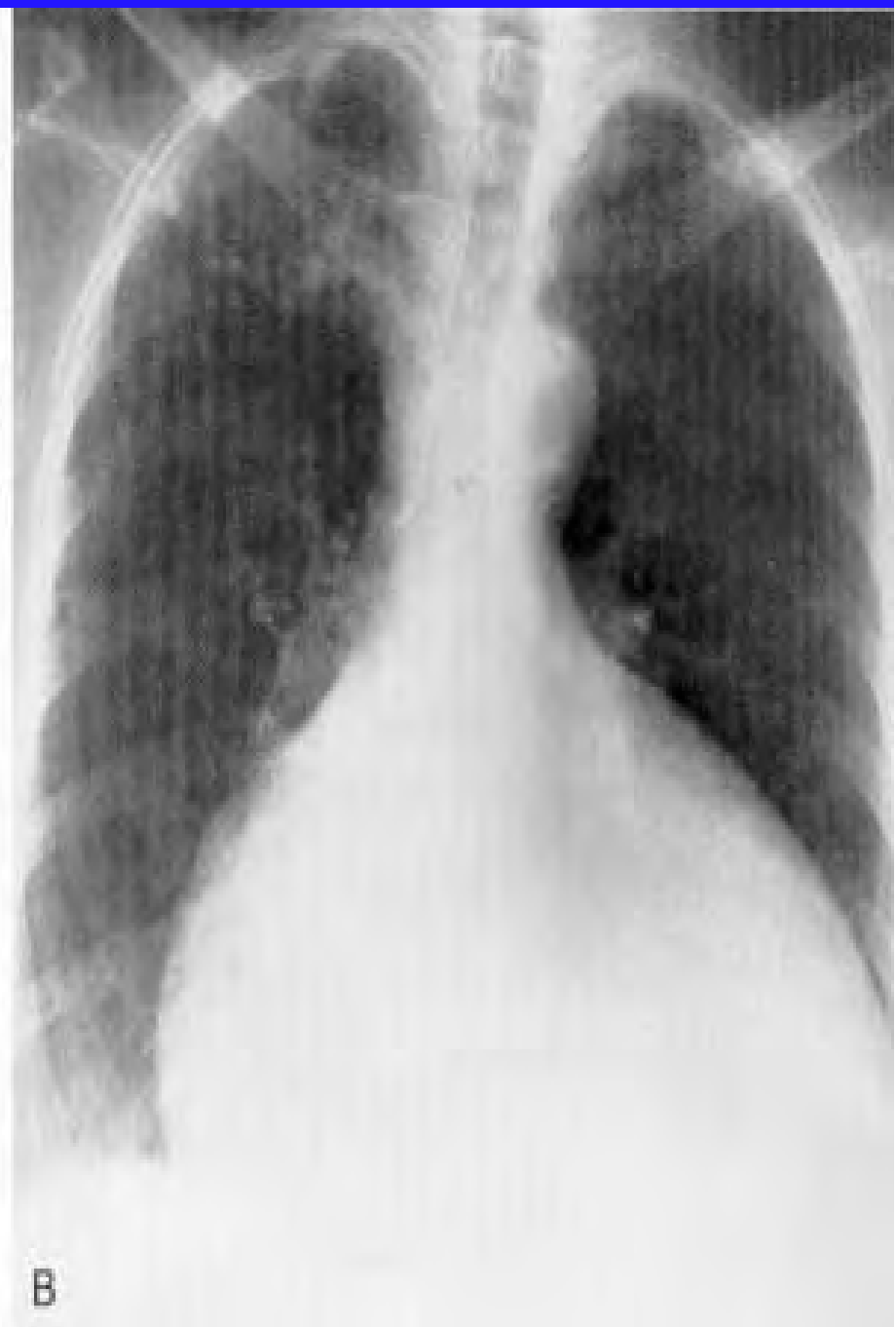

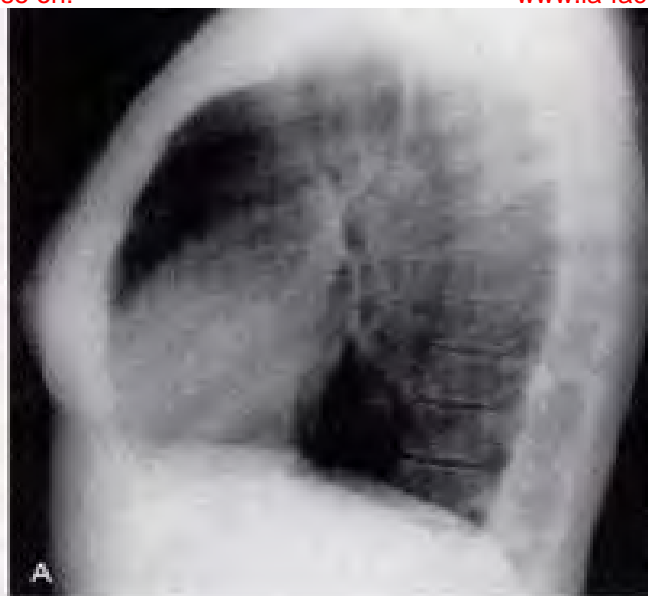

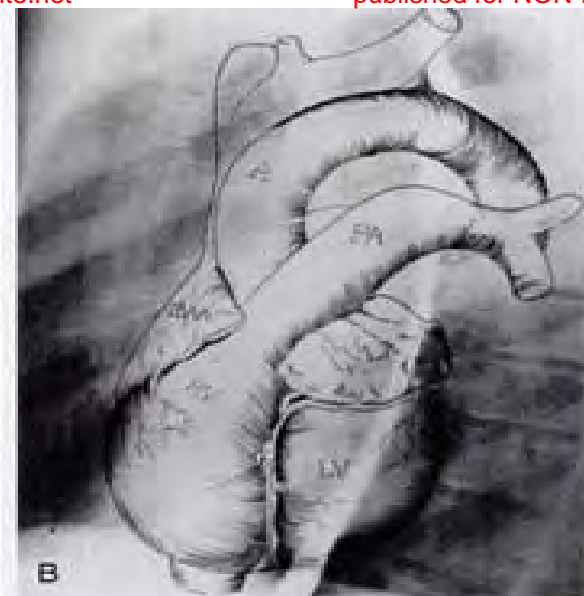

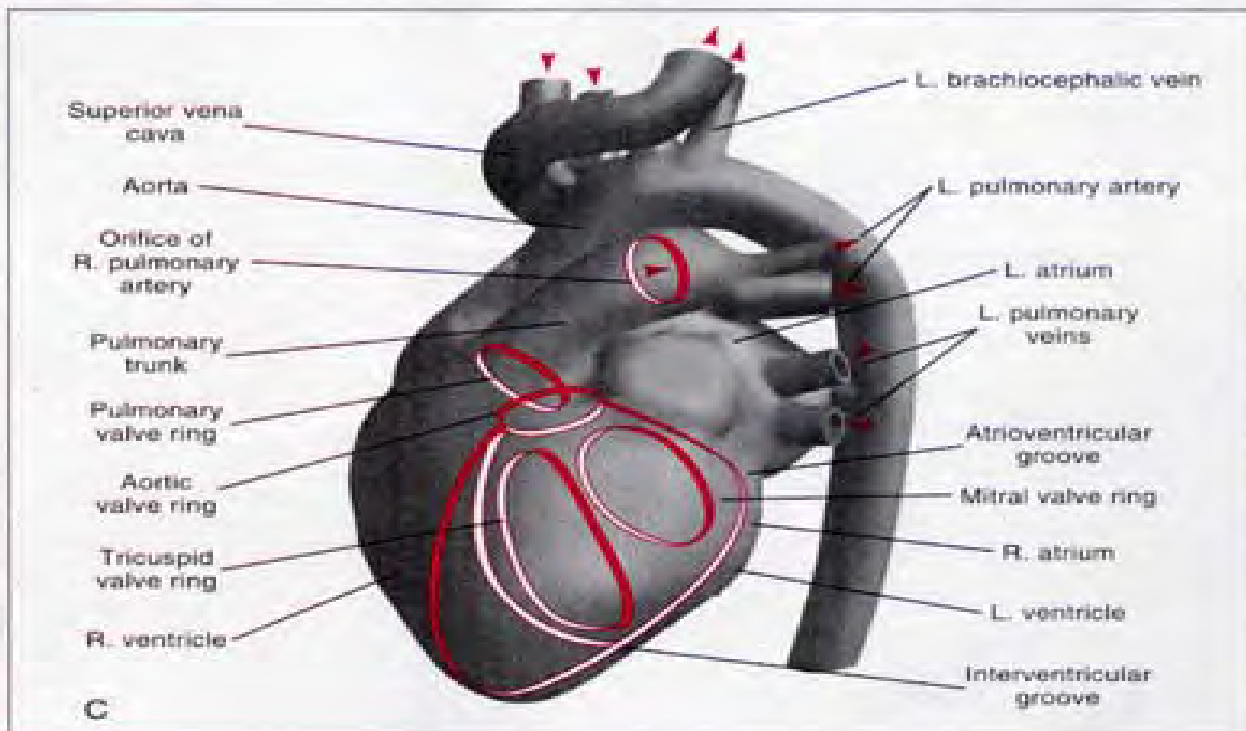

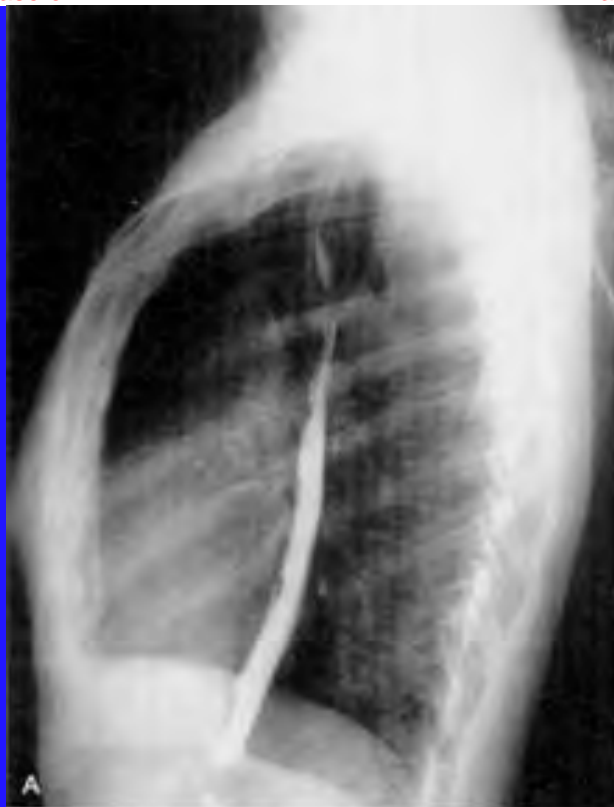

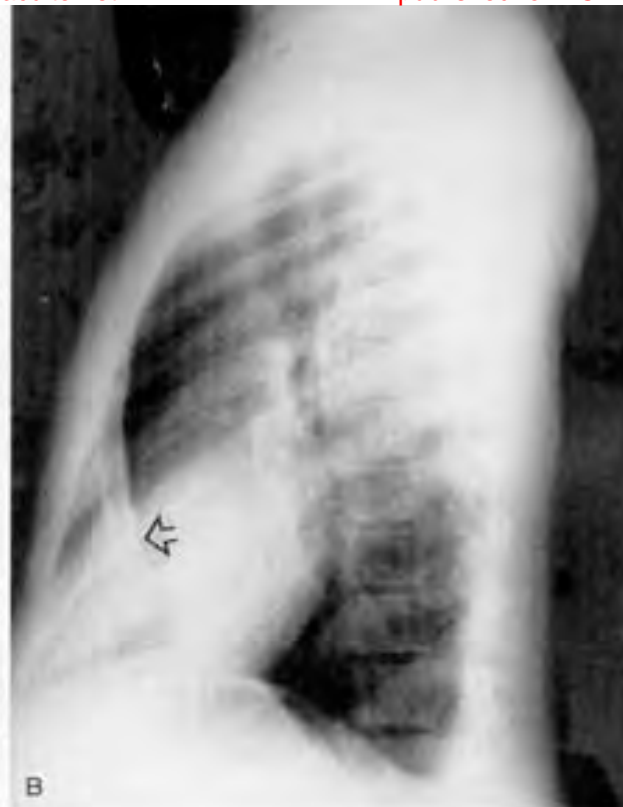

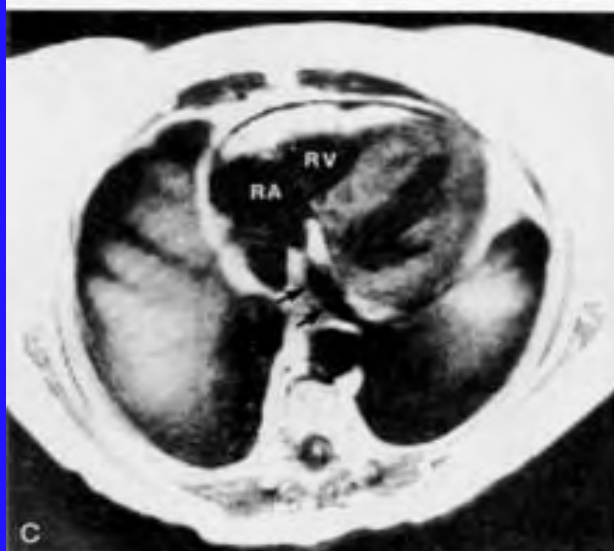

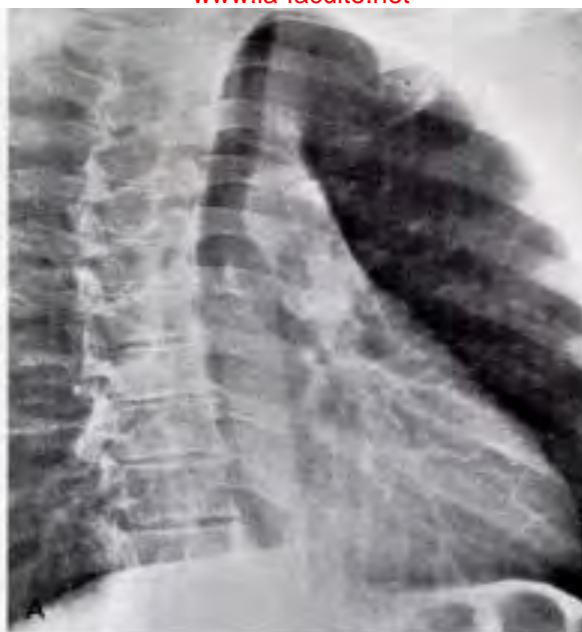

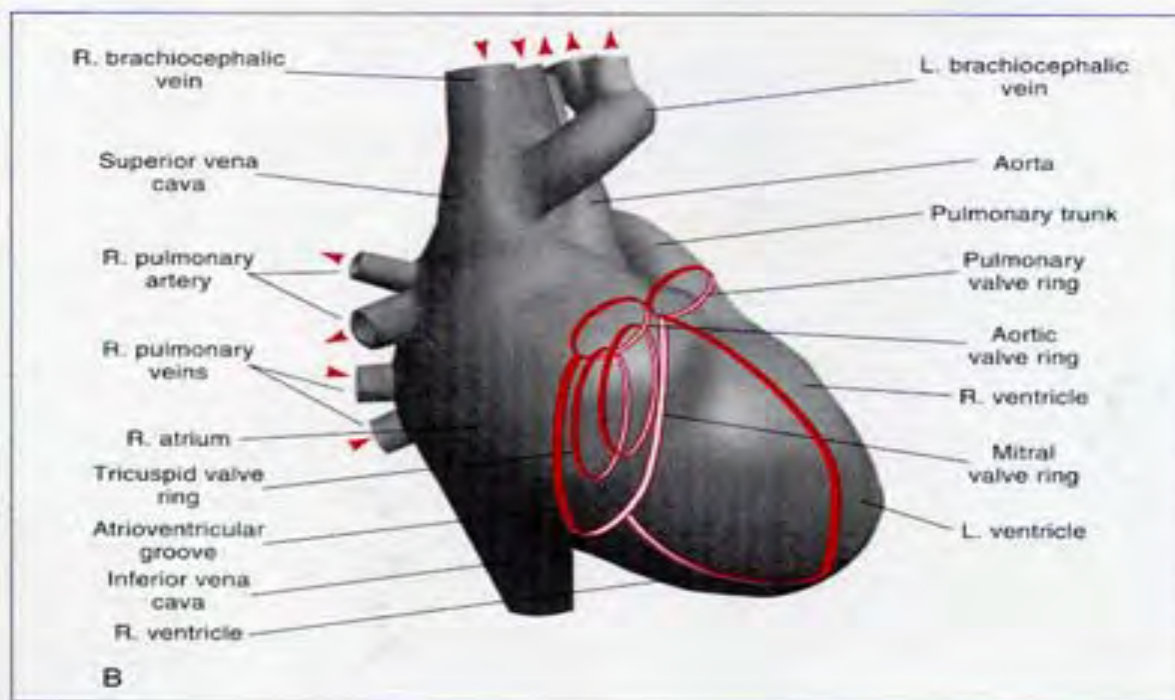

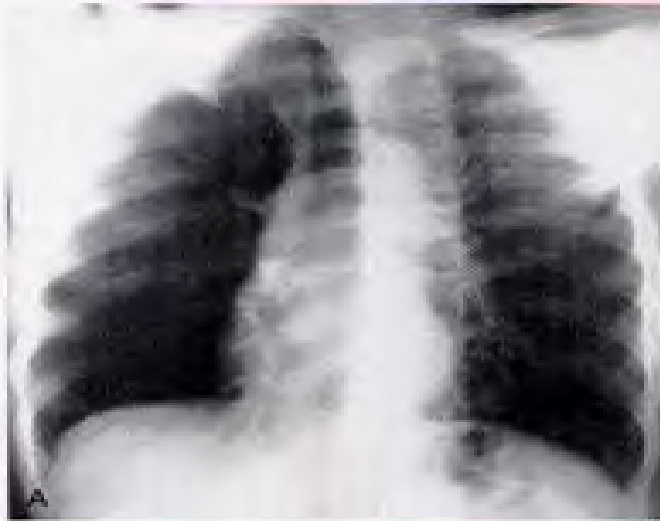

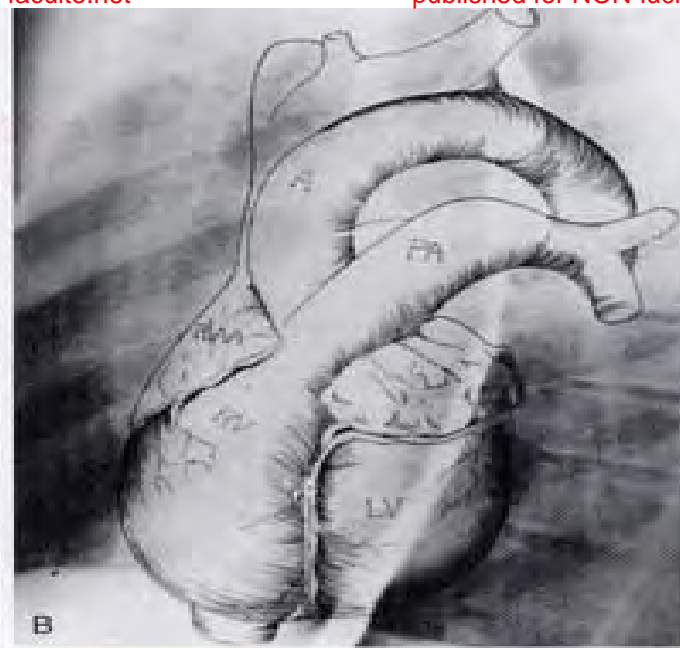

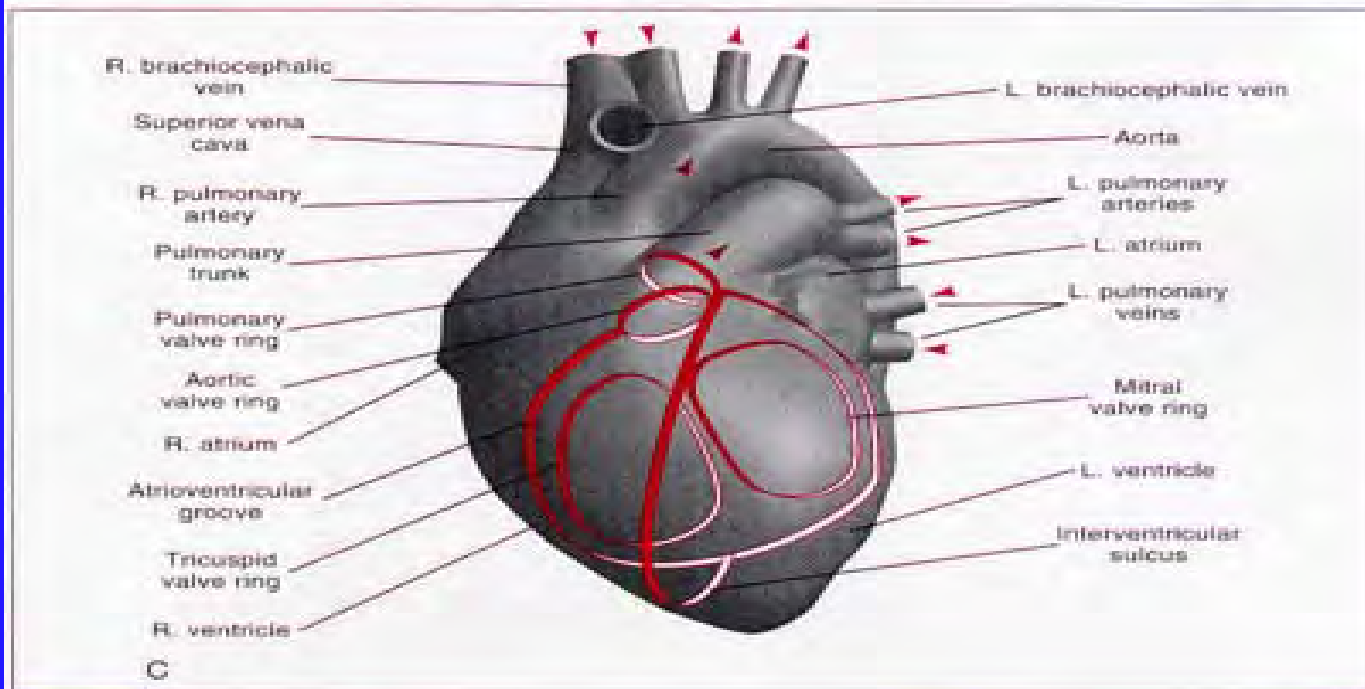

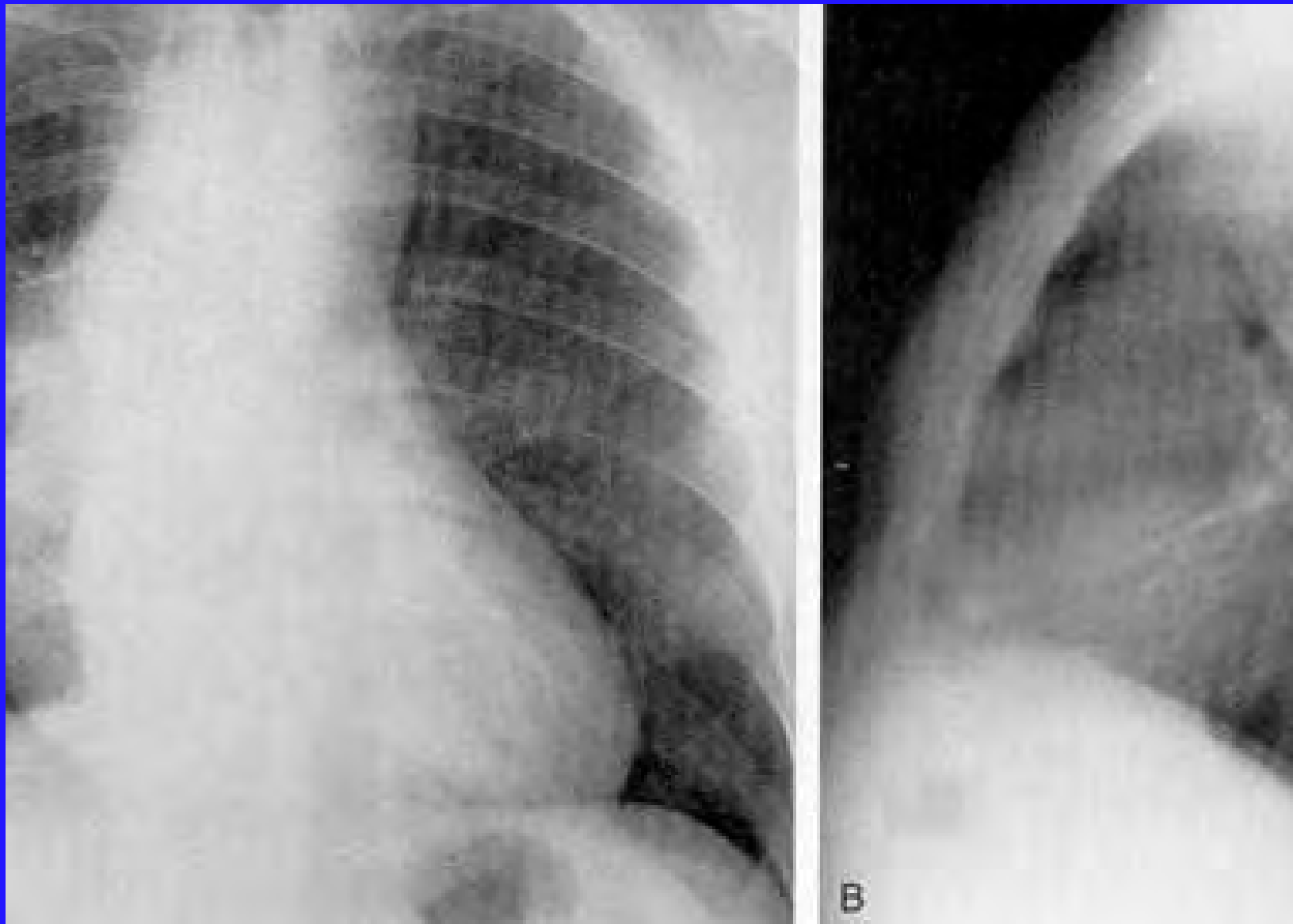

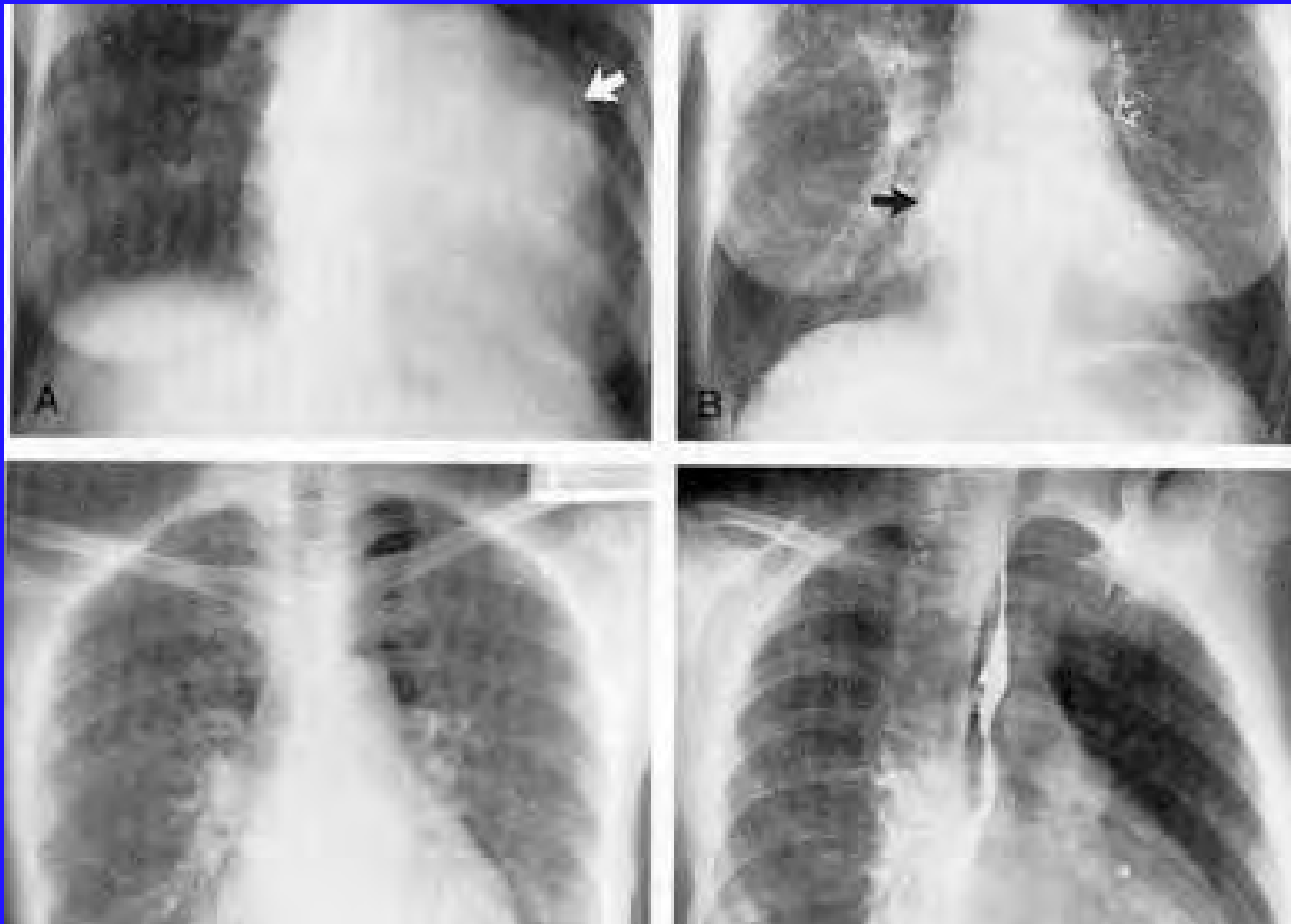

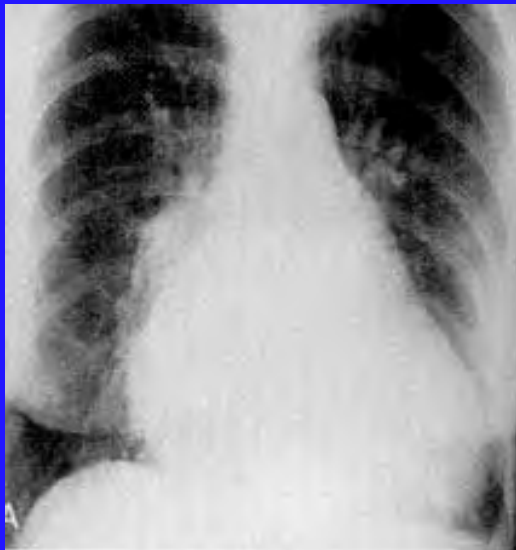

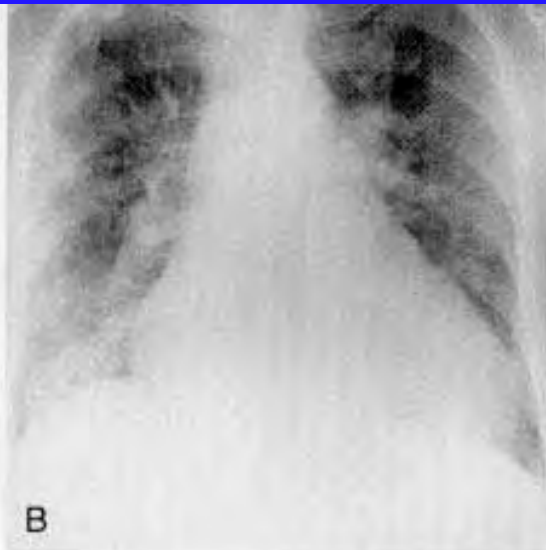

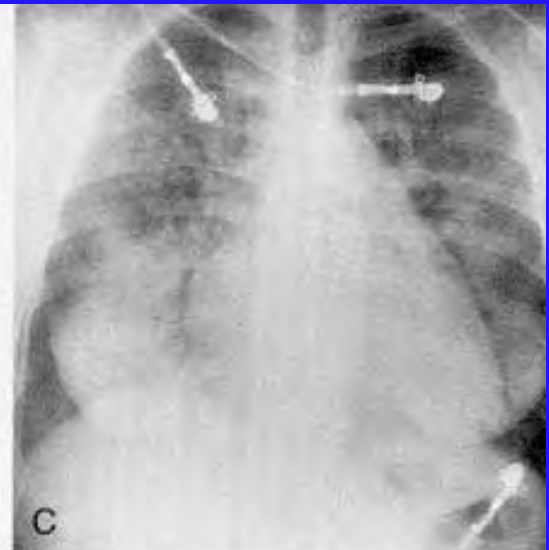

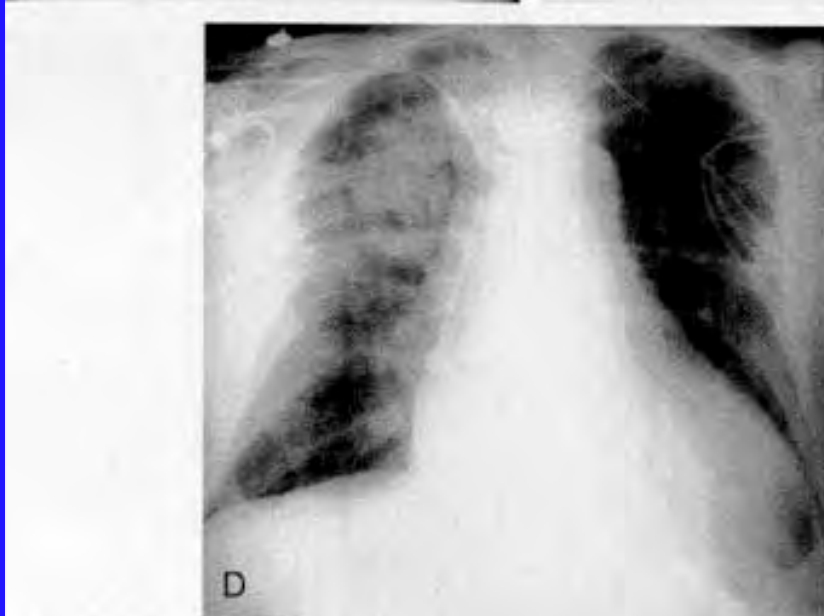

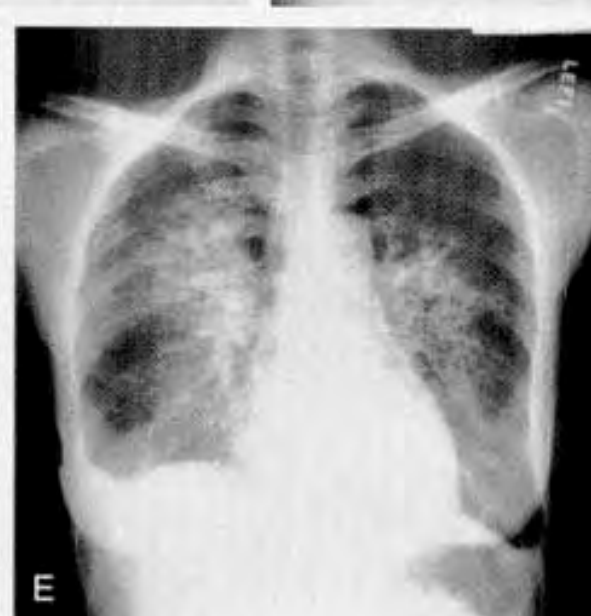

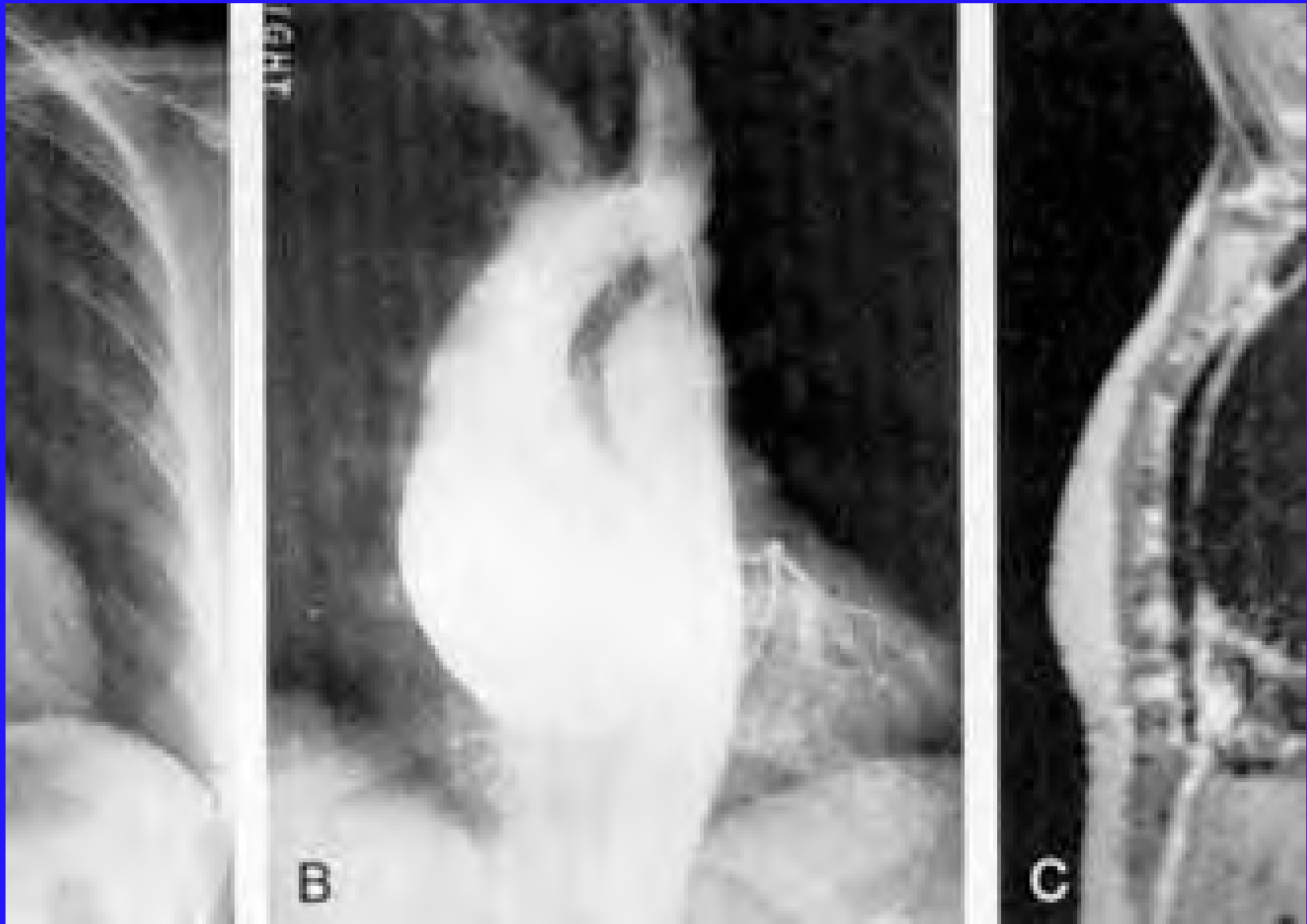

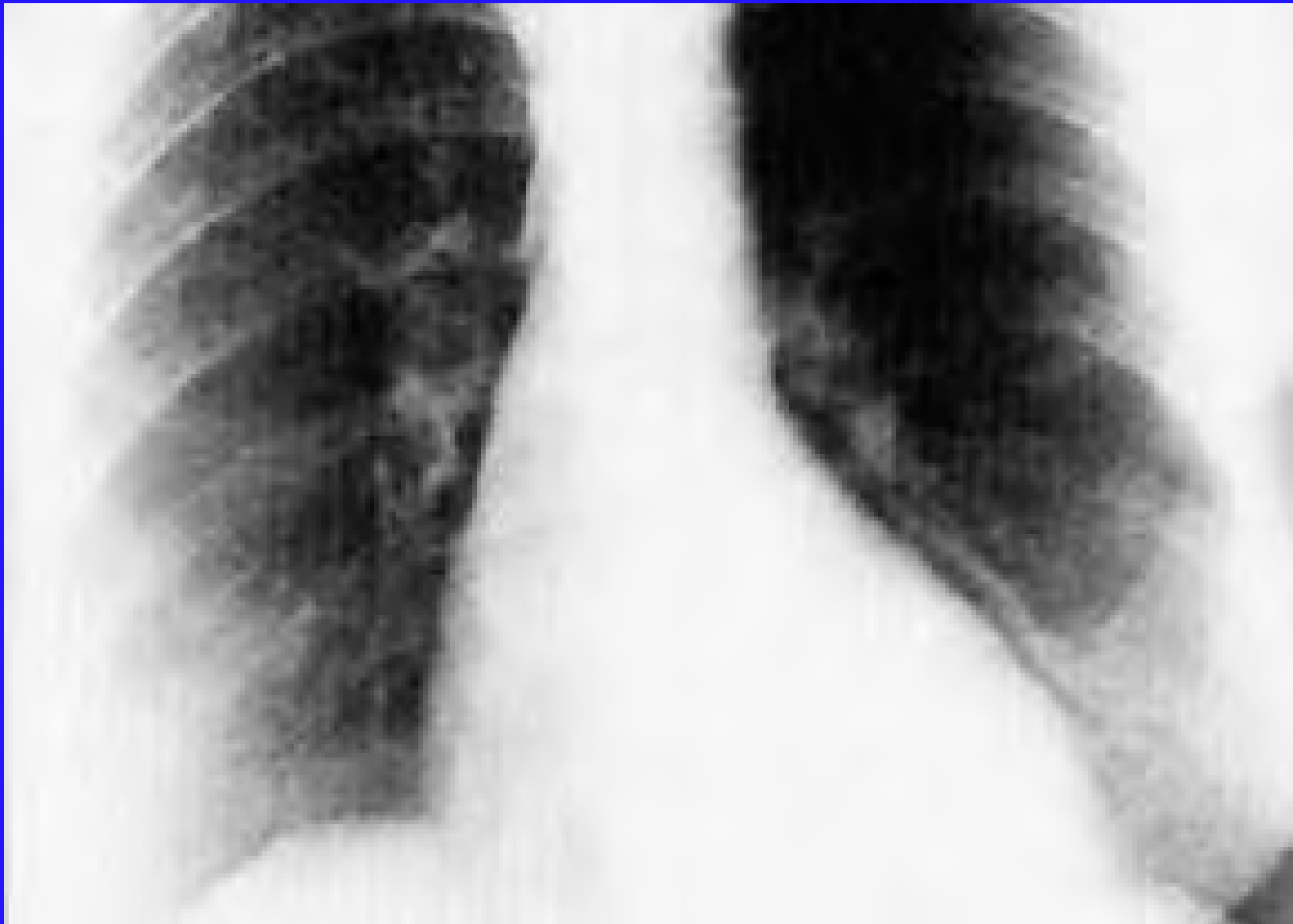

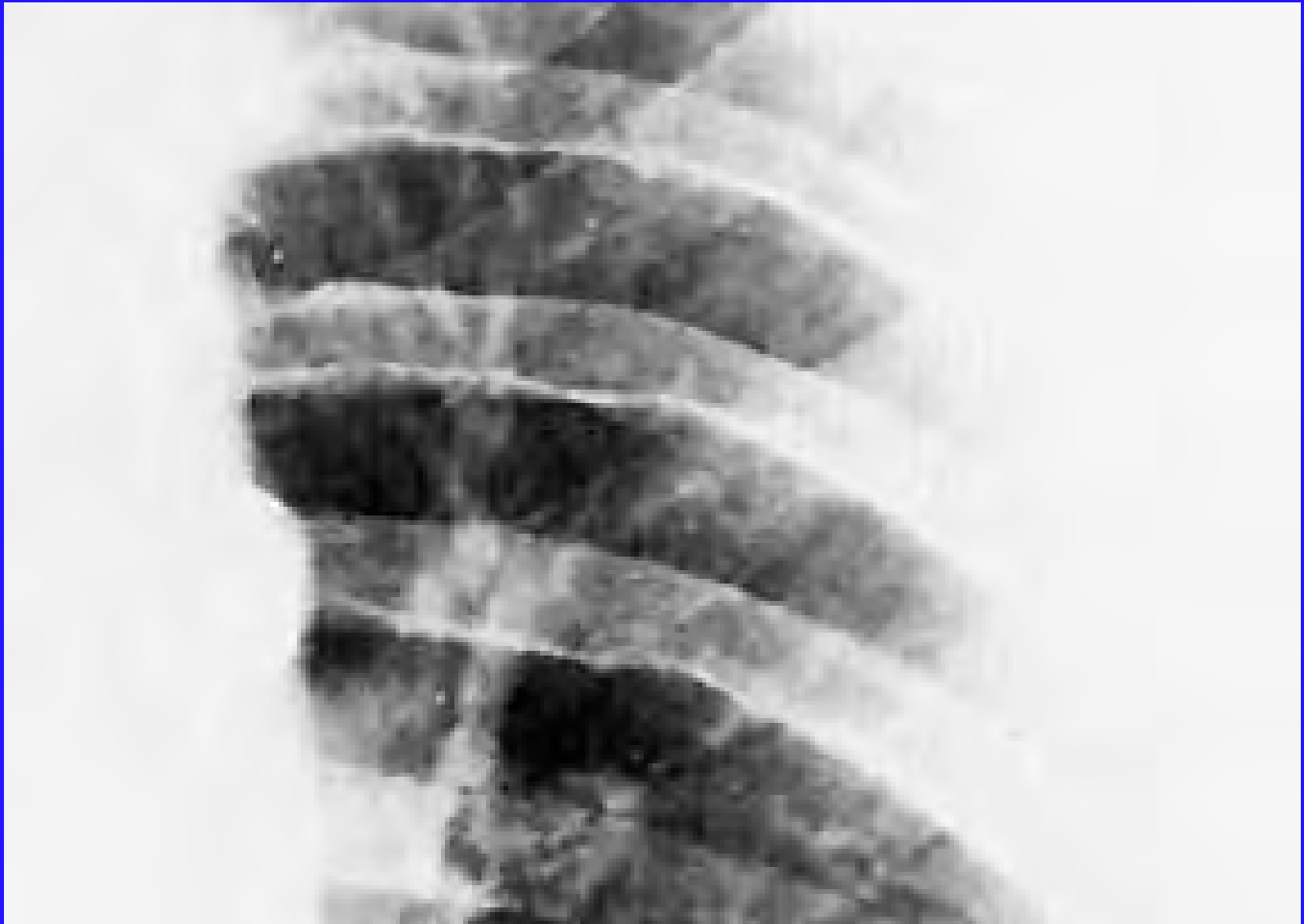

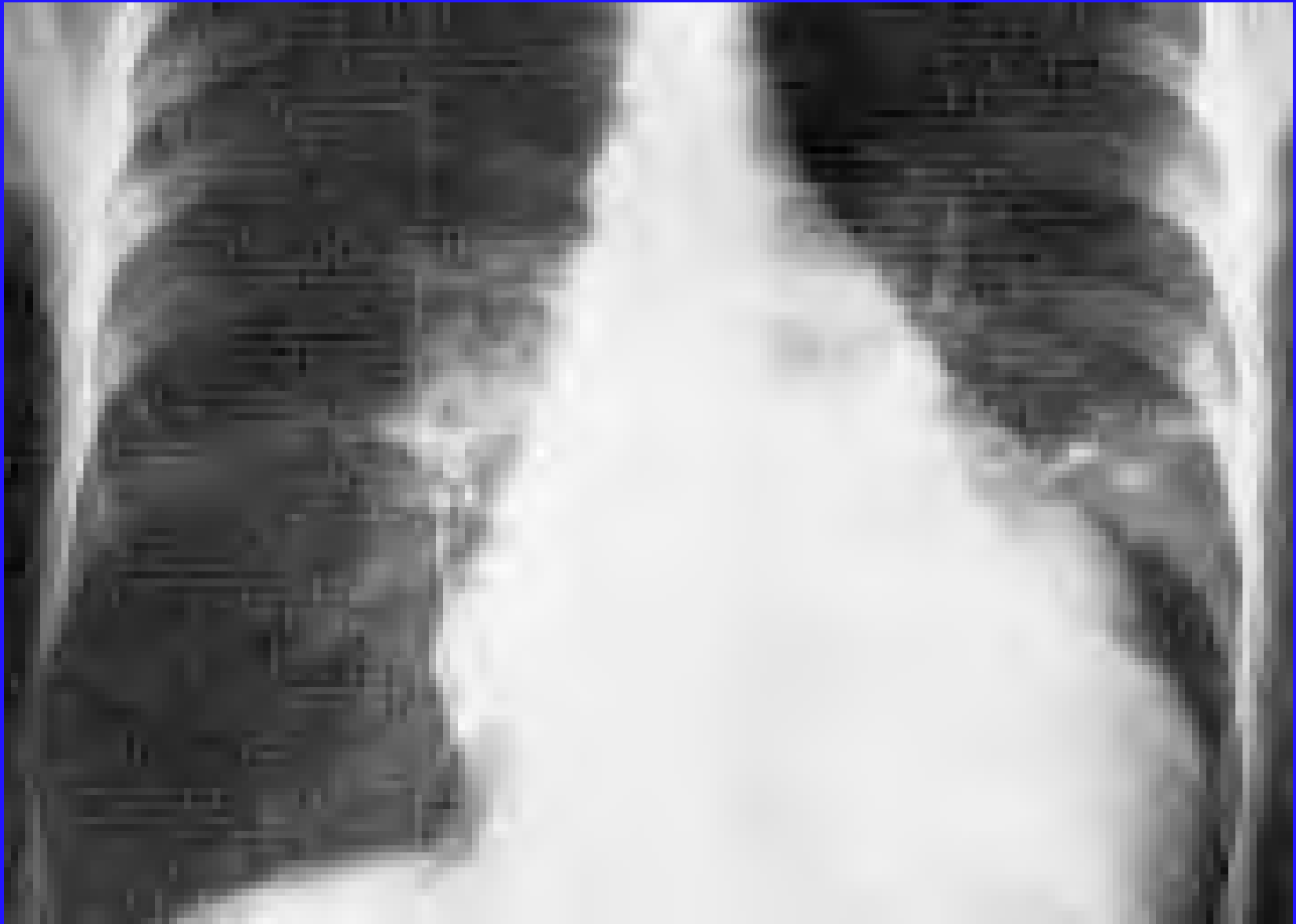

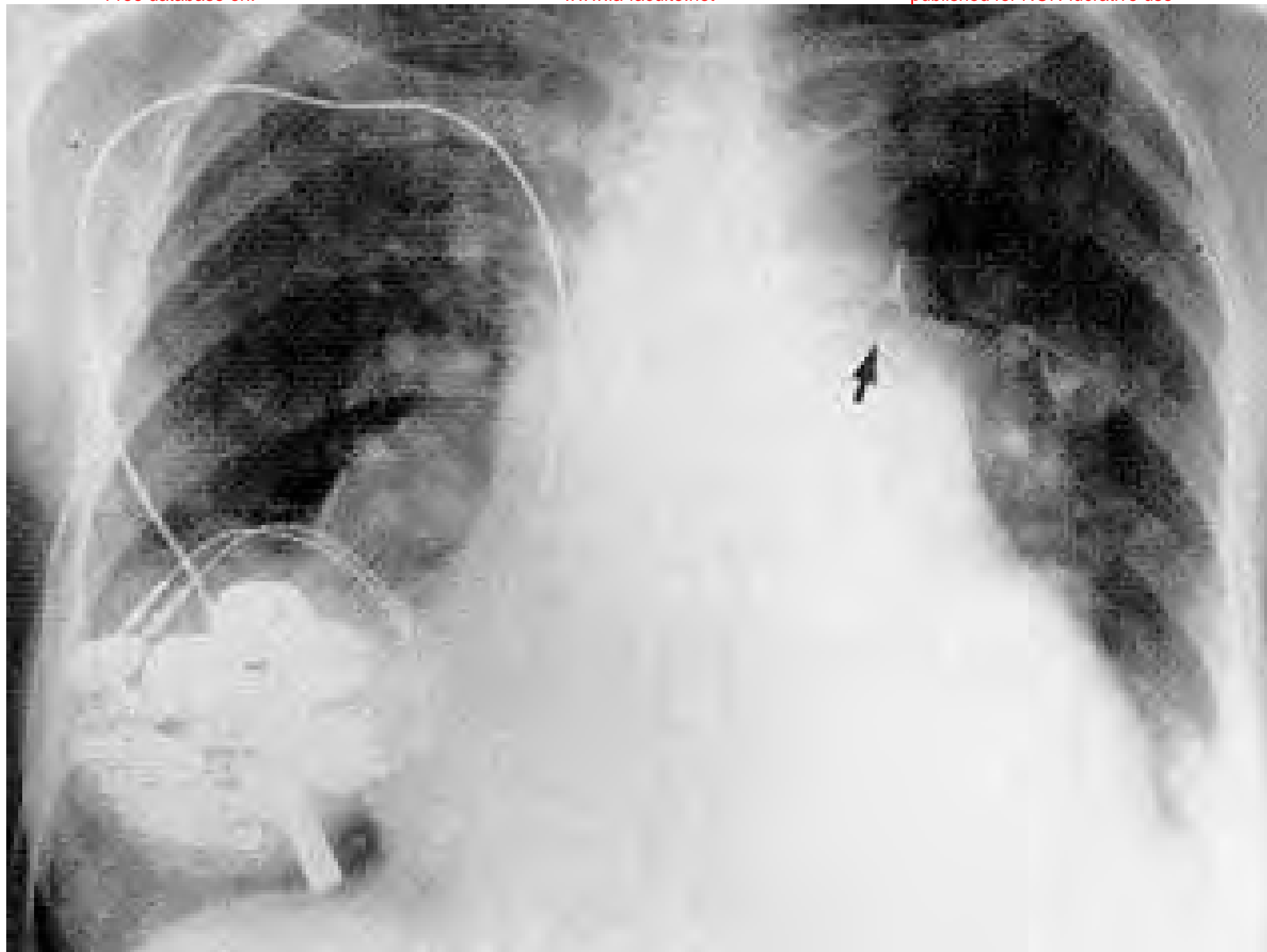

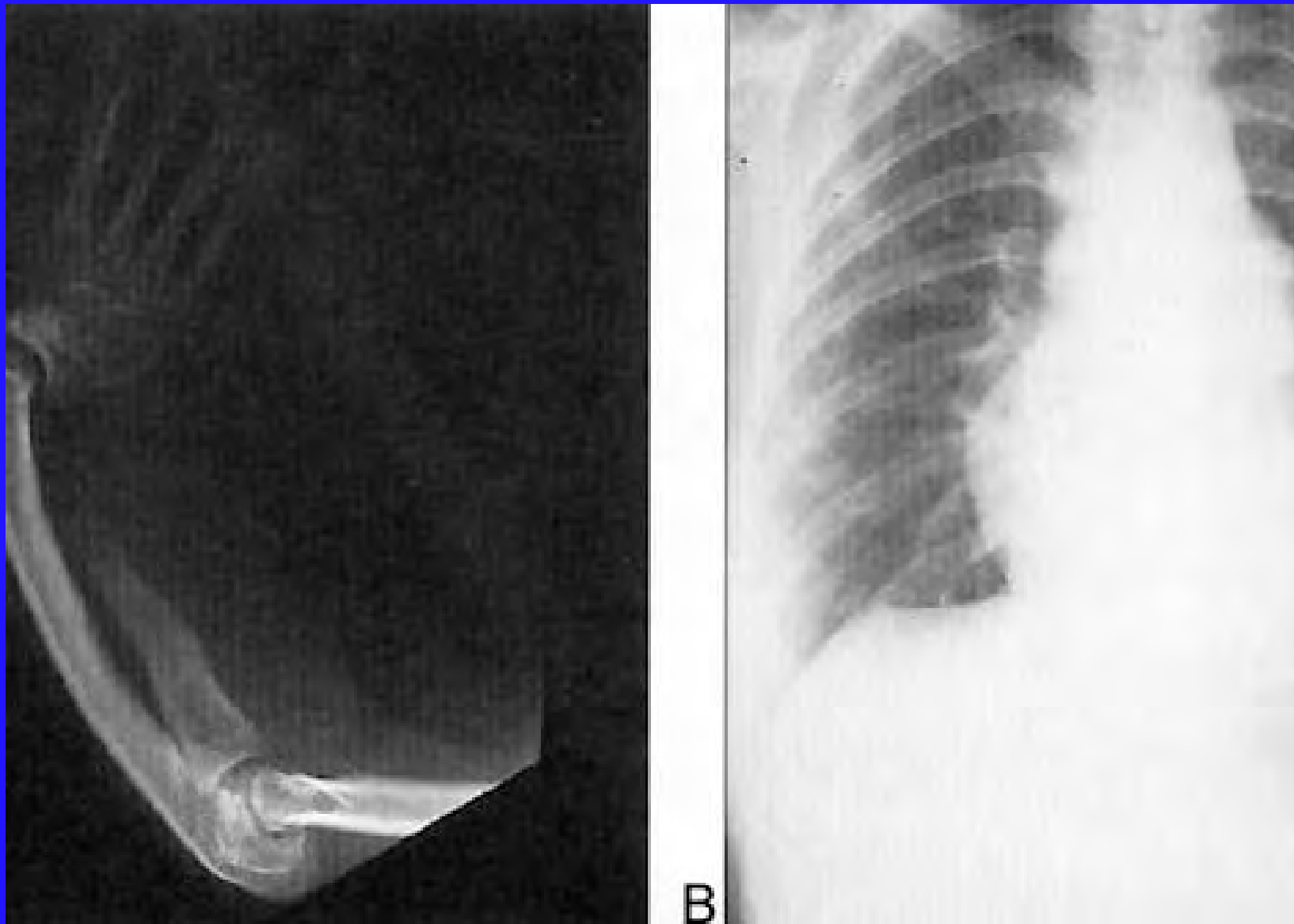

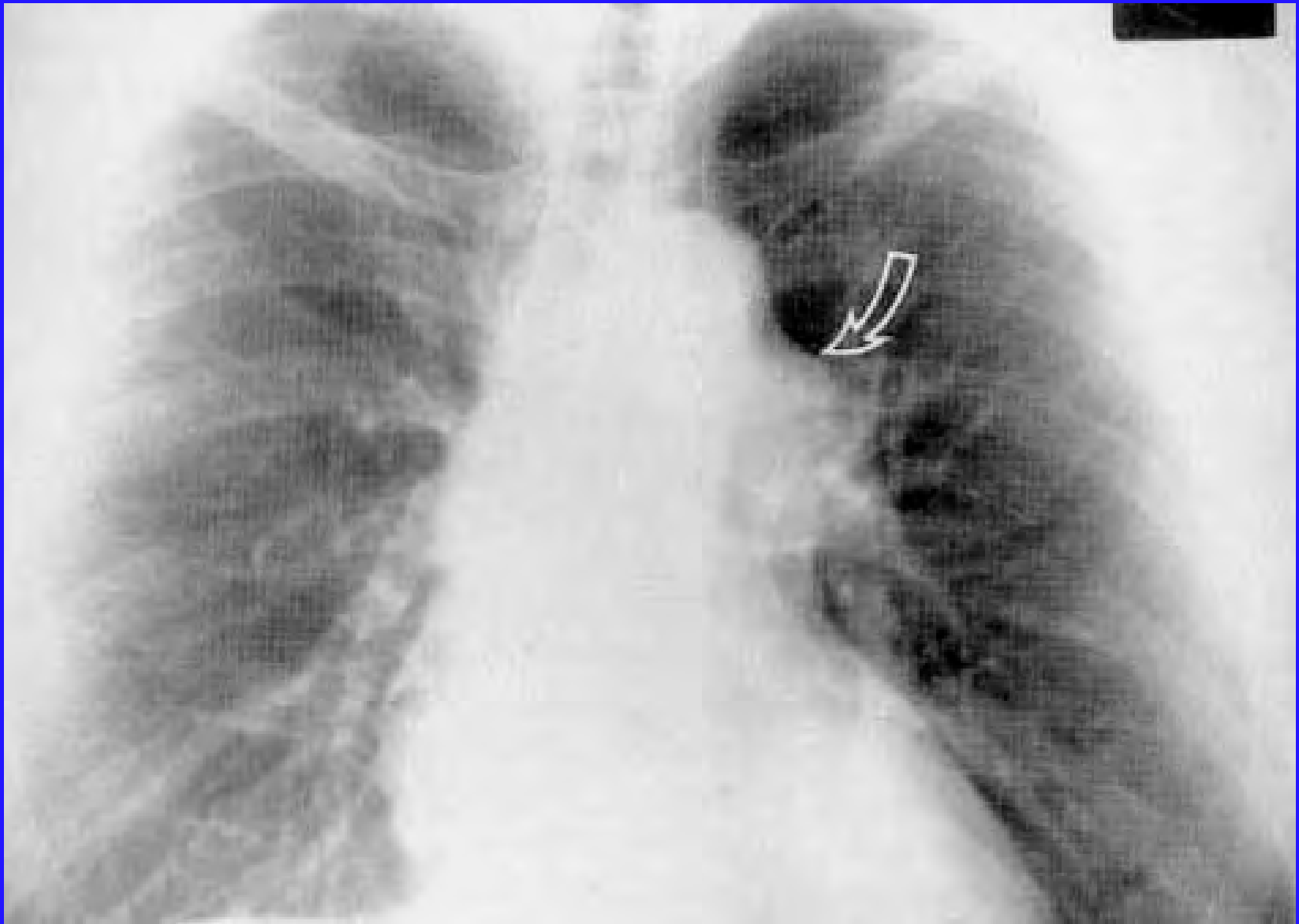

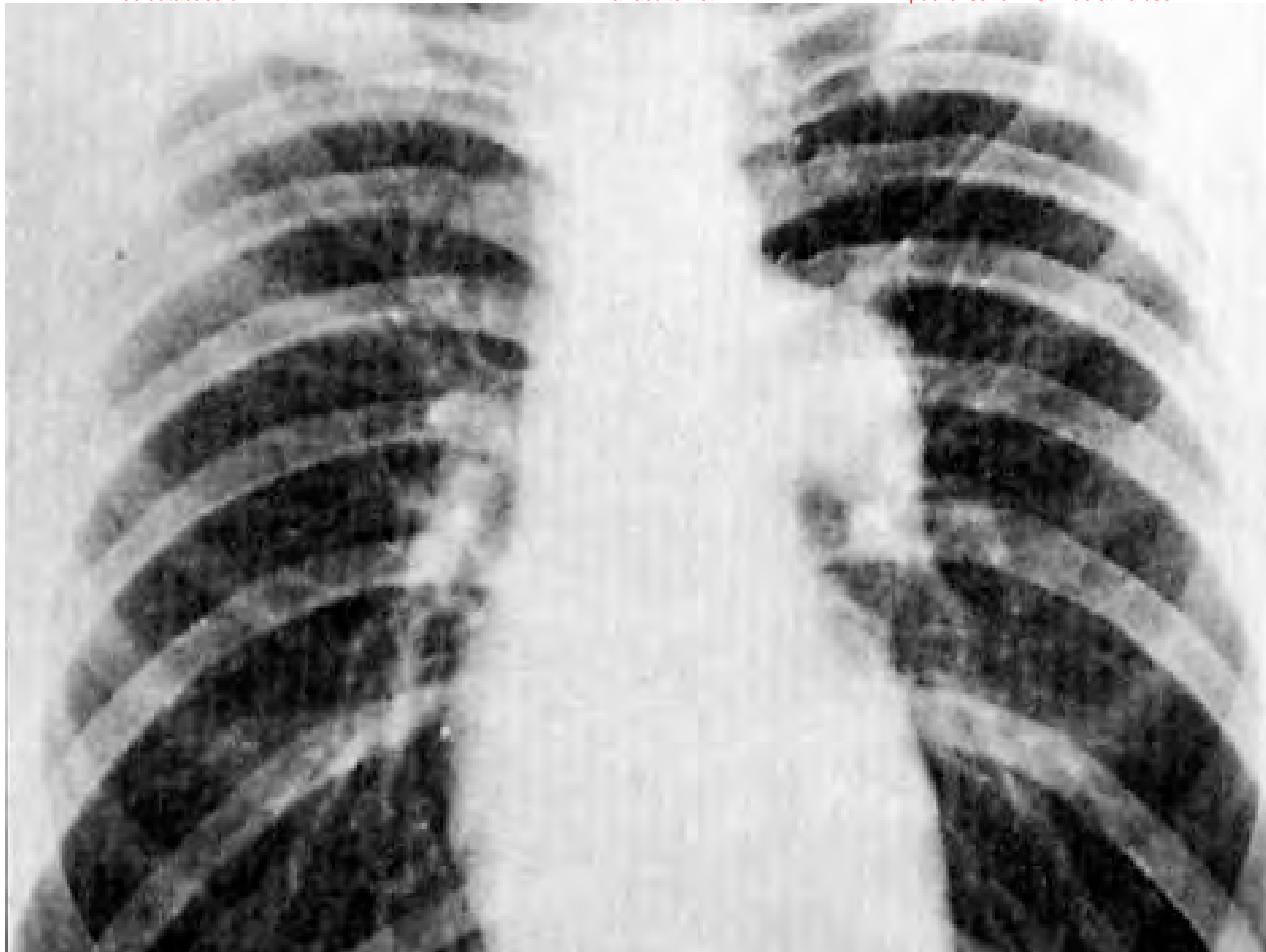

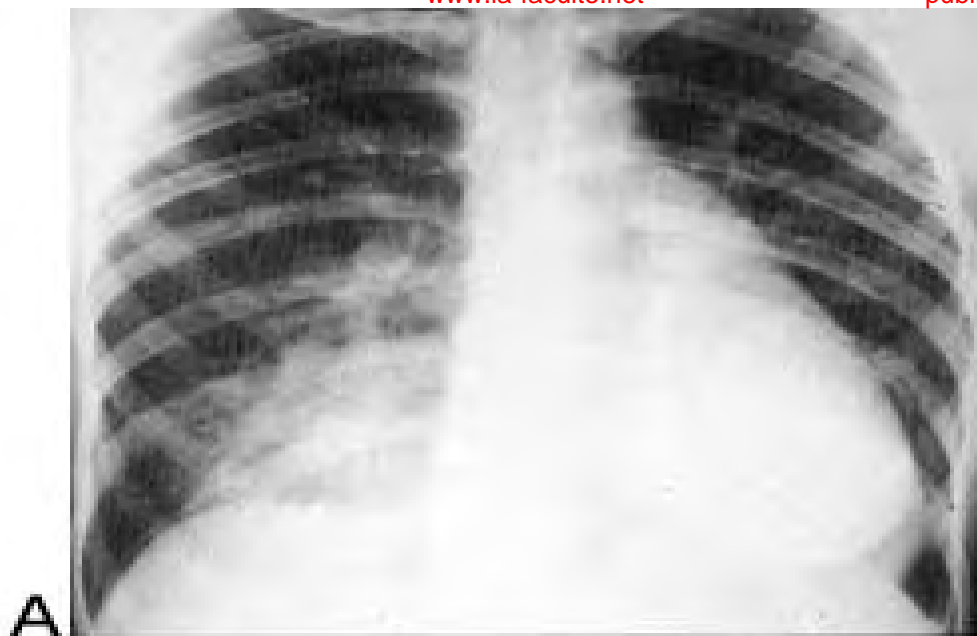

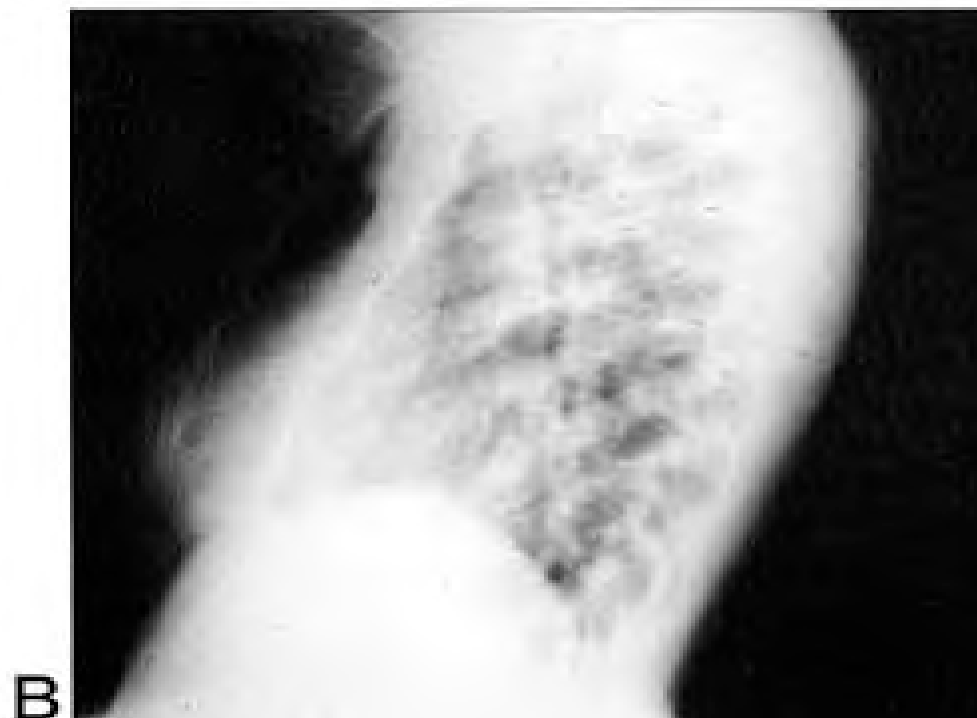

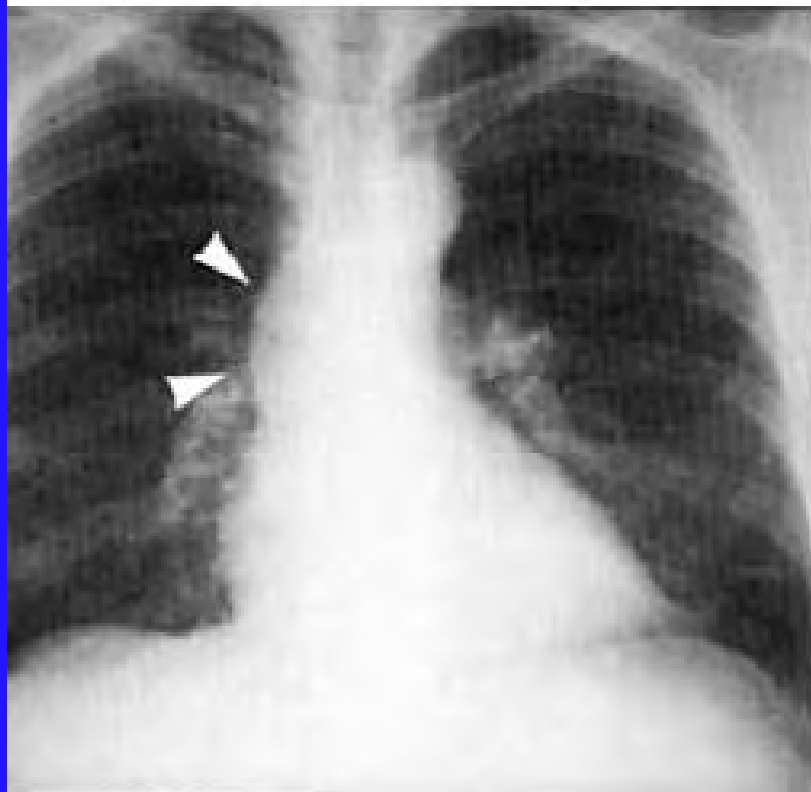

B

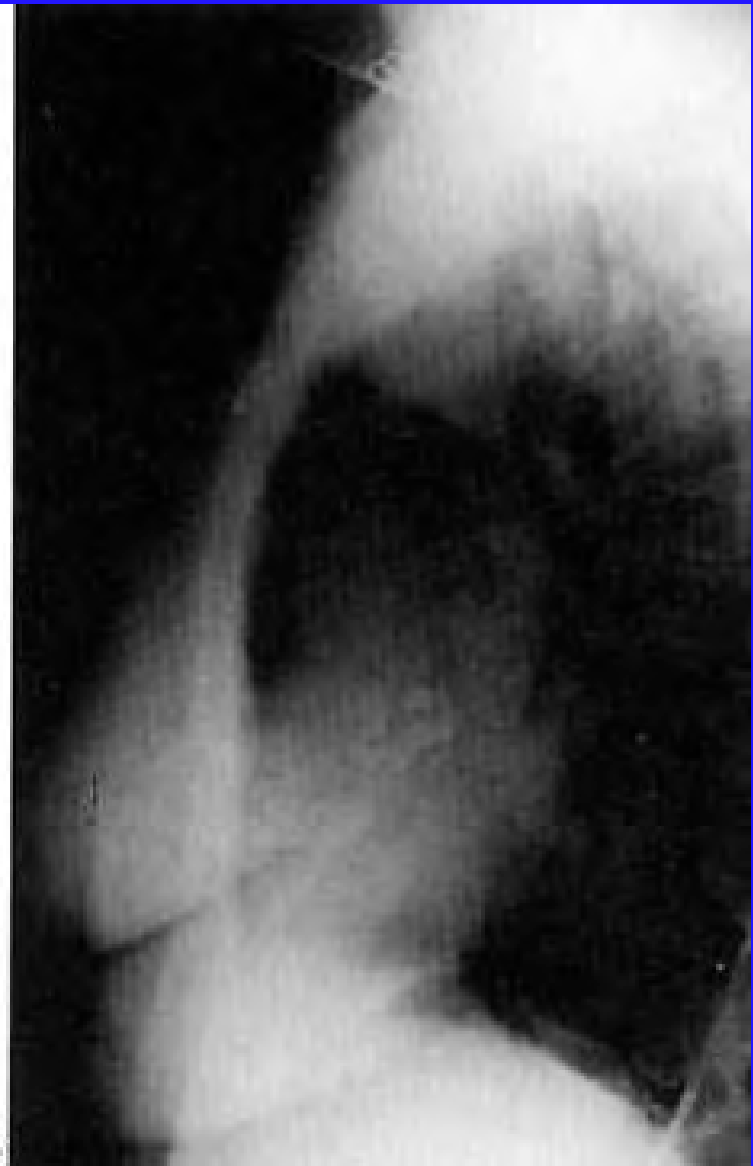

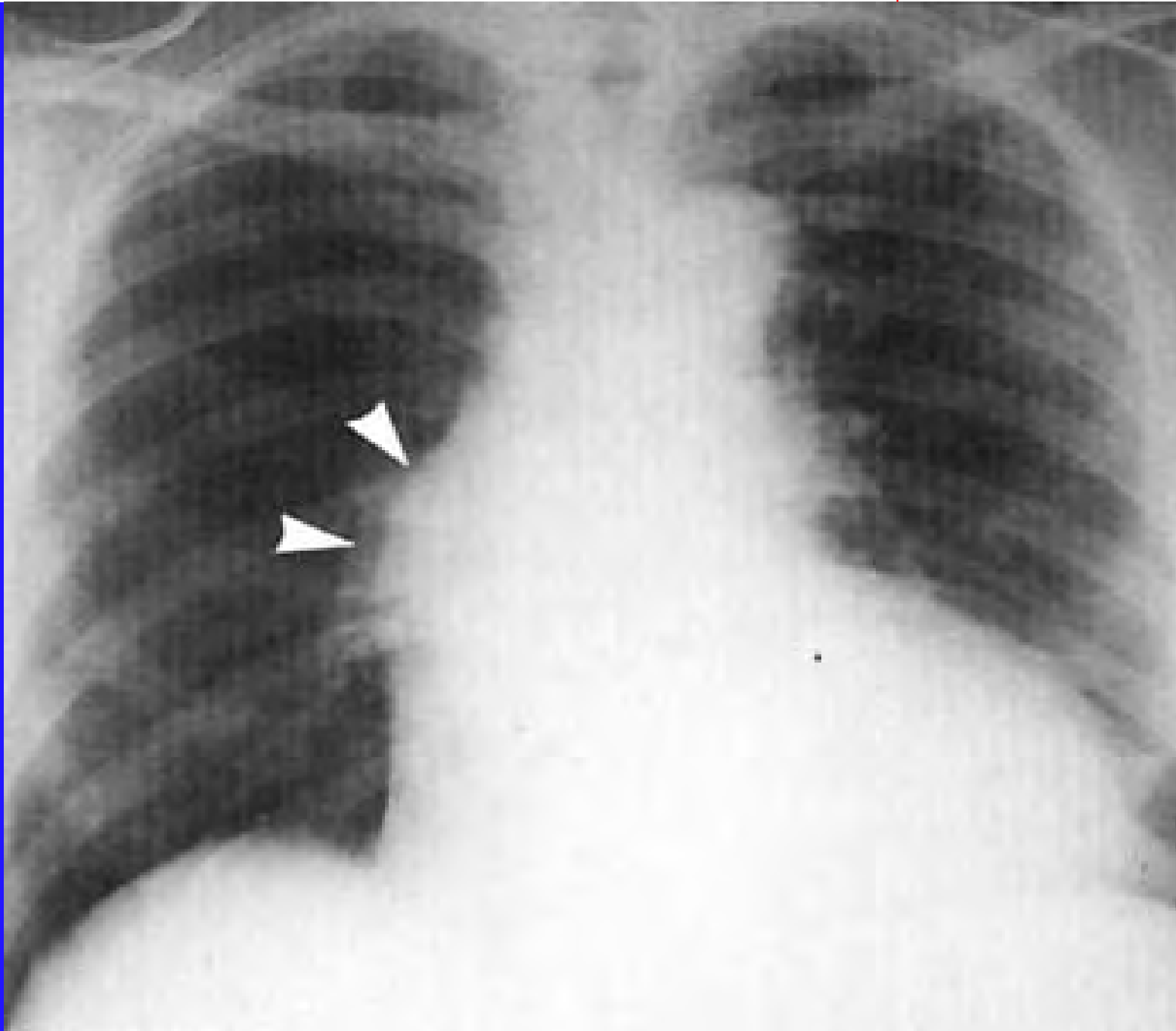

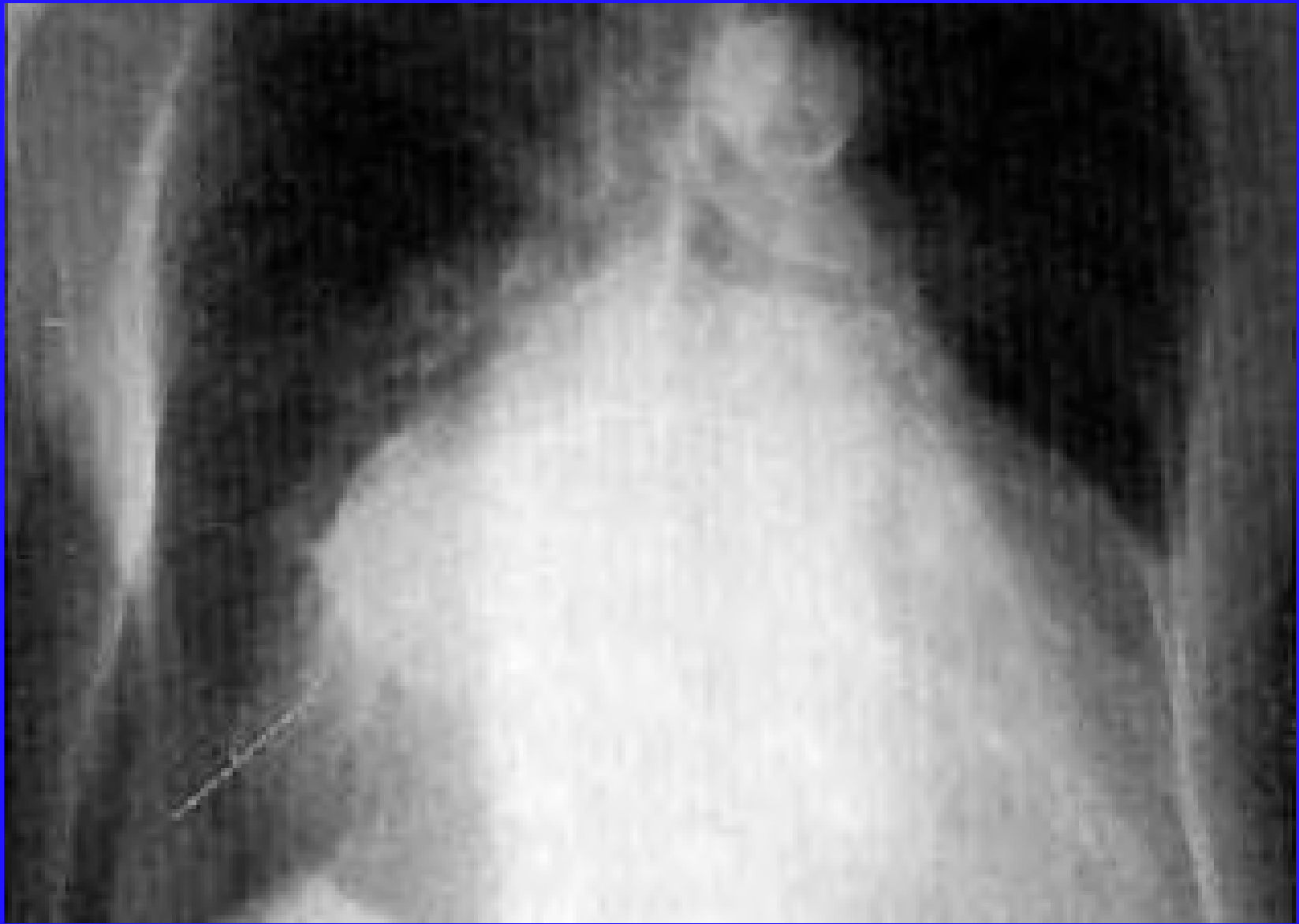

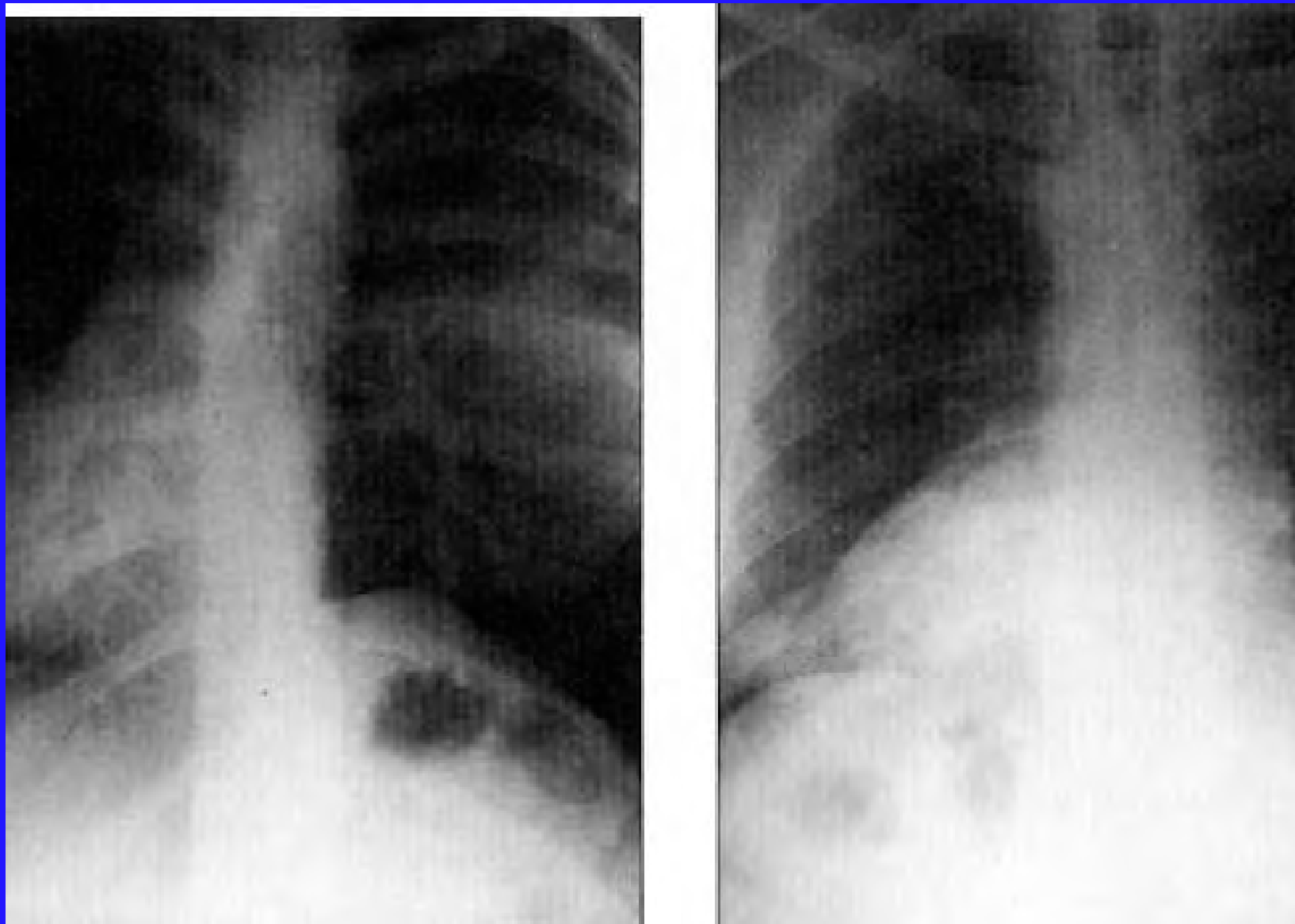

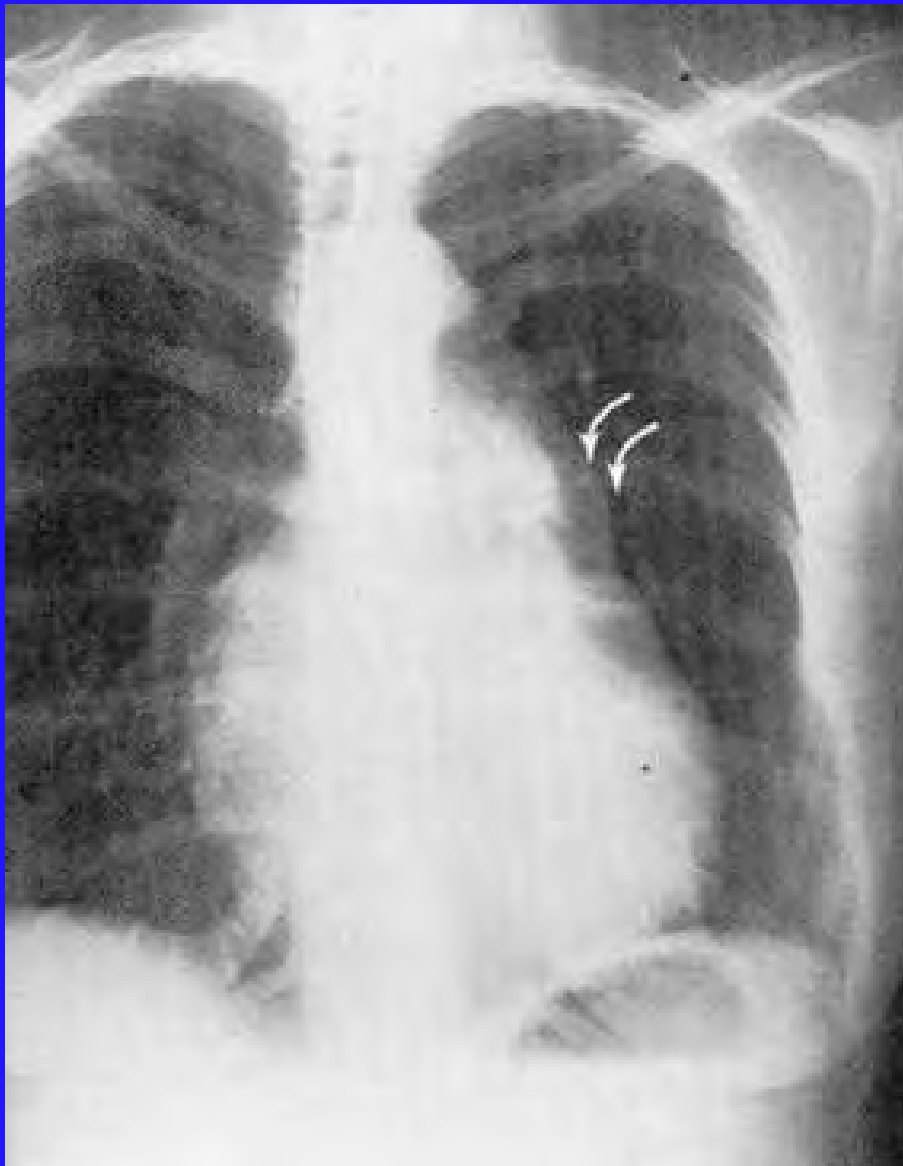

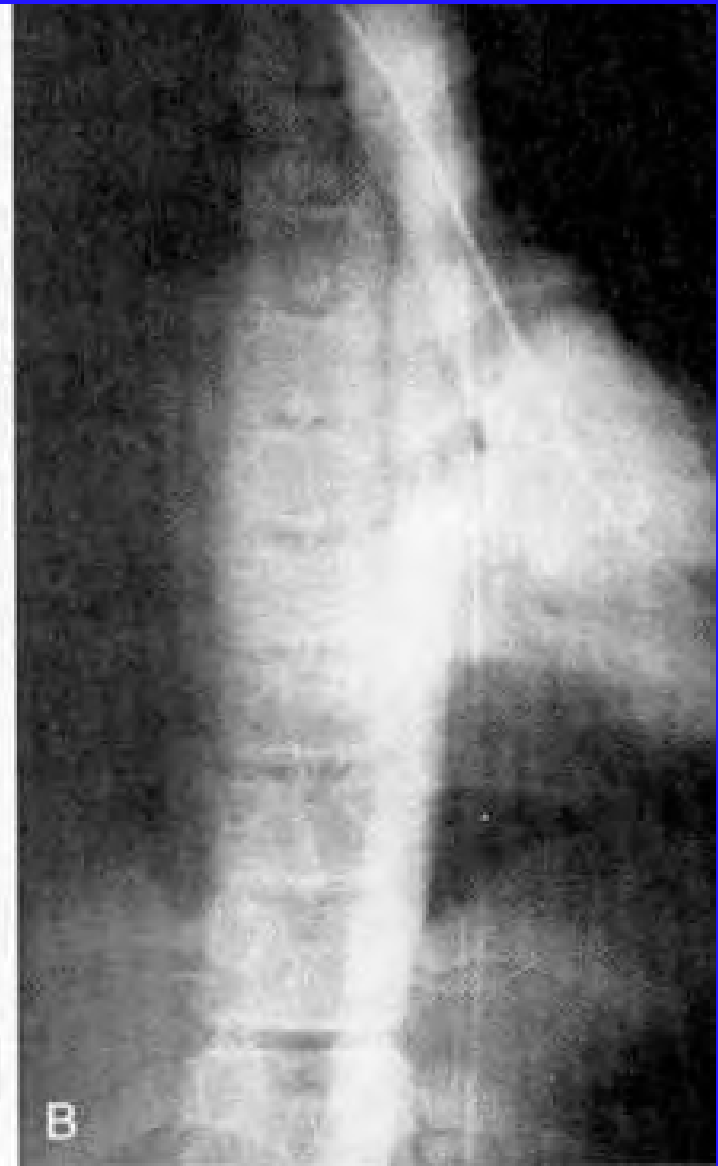

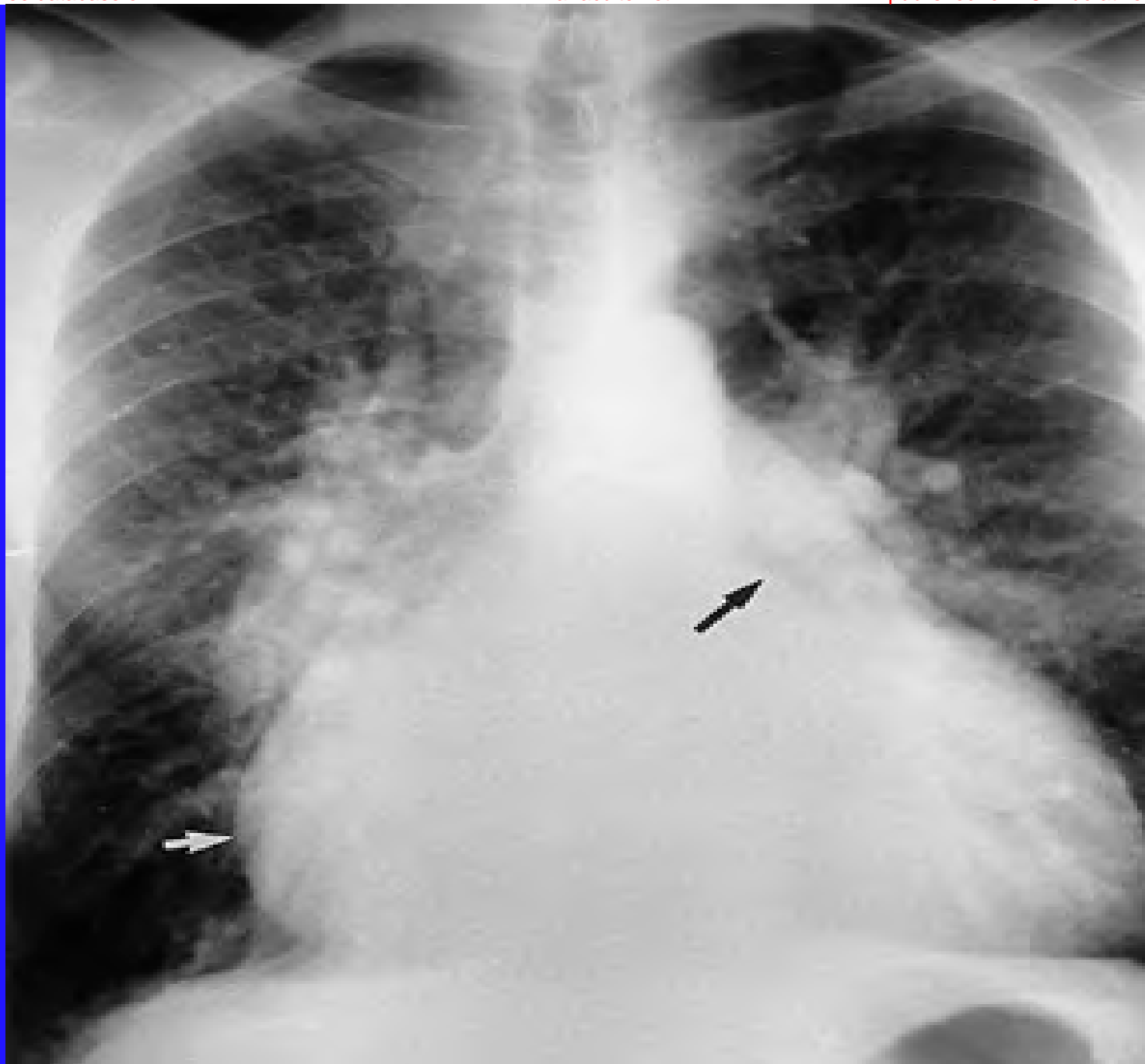

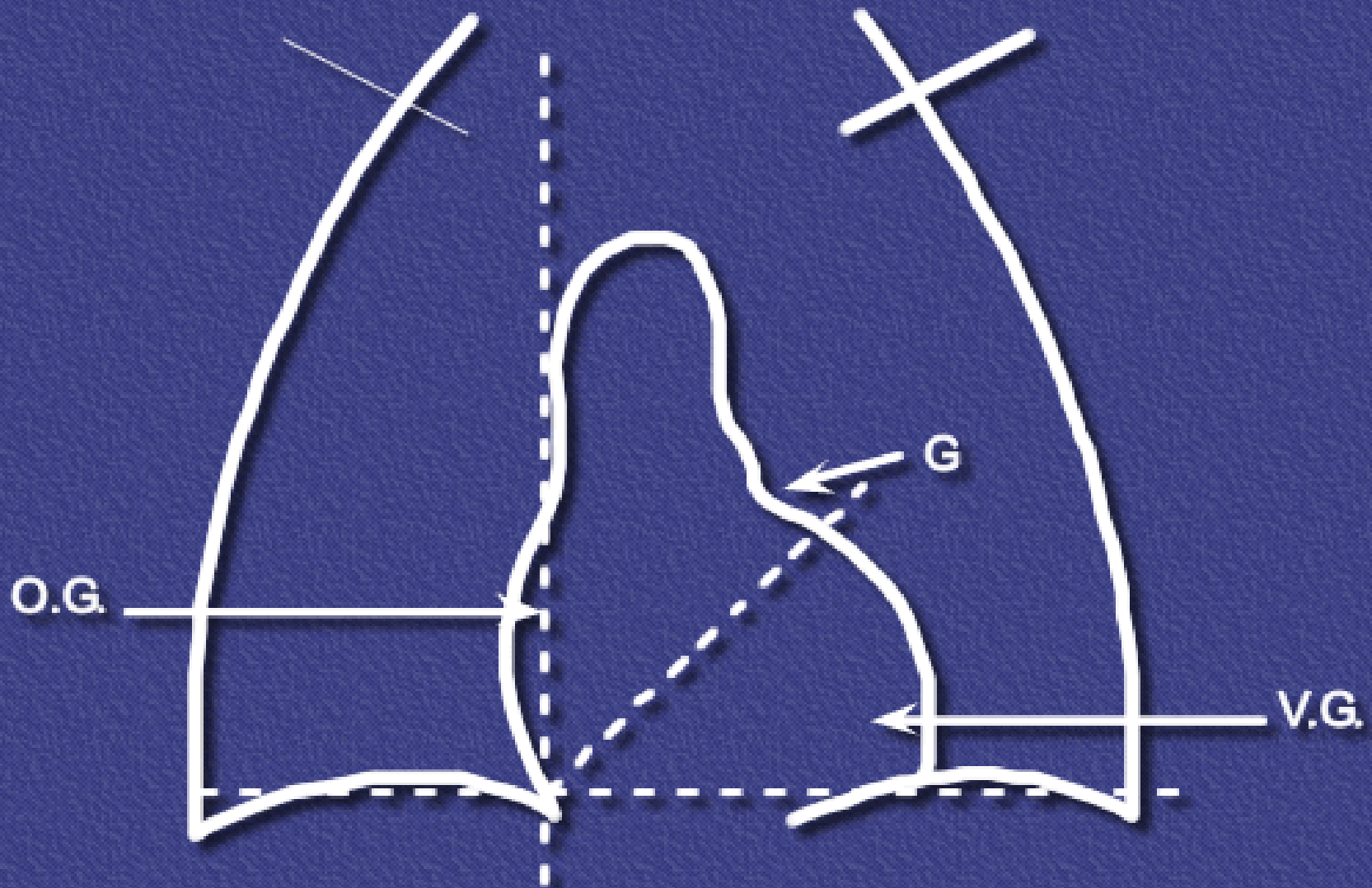

Aspect radiologique de l'insuffisance mitrale : HVG + HAG (Face)



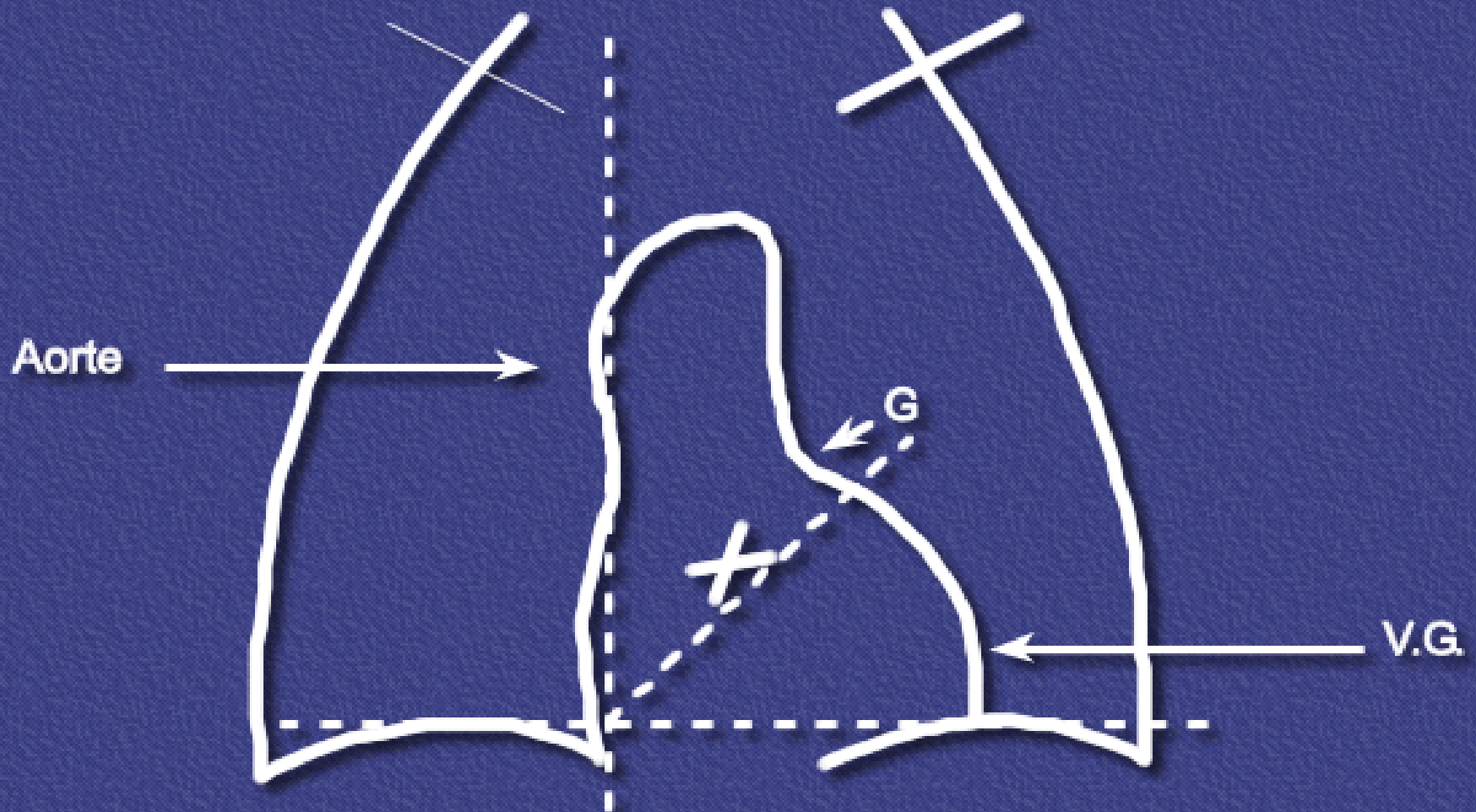

x=localisation des calcifications aortiques

Aspect radiologique du rétrécissement aortique (Face)